

**PATIENT INFORMATION:**

---

Patient: WRAMC VC-023M  
Patient ID:  
Study Date: 7/12/2002  
Referring Physician: HWANG

**INTRODUCTION:**

---

A 64 year old male presents with:

Screening

Others: 64y/o WM here for enrollment into Virtual Colonoscopy protocol. Patient states doing well w/o change in BM, wt loss, blood in stool. Patient ave risk for colon cancer w/o FH of colonic polyps, colon ca or polyposis syndromes. Patient w/o positive stool guiac test or h/o iron def anemia w/in past 6 months. Patient has had no prior evaluations for colon cancer screening including normal colonoscopies w/in 10 yrs, and normal ACBE w/in past 5 yrs. Patient w/o h/o adenomatous polyps, colorectal cancer, IBD, HNPCC or FAPS. No h/o rectal bleeding, hematochezia, or unintentional wt loss w/in past 12 months. Patient not pregnant or breast feeding and has no contraindications for colonoscopy in general or to fleets prep.

**COLON FINDINGS:**

---

(Supine) Normal finding in the cecum at 220.3 cm from rectum.



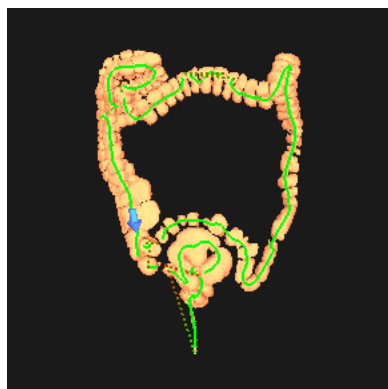

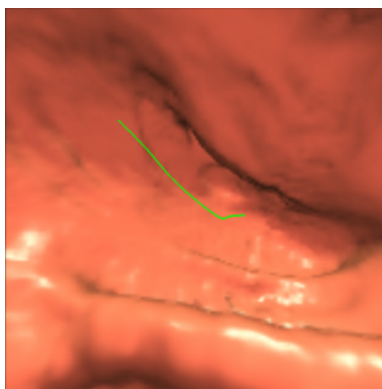

NON DISTENDED AREAS (distances measured from rectum):

Segment Sigmoid  
22.0 cm. - 38.5 cm.  
(Supine)



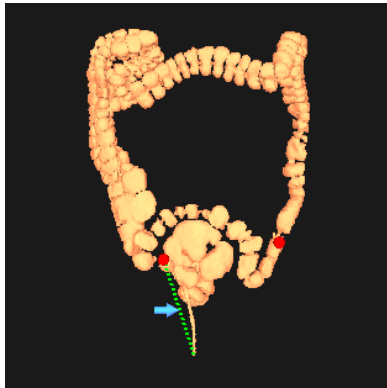

Segment Sigmoid  
44.7 cm. - 46.6 cm.  
(Prone)



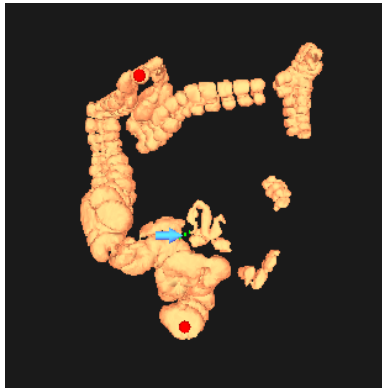

Segment Descending colon  
58.5 cm. - 61.9 cm.  
(Prone)



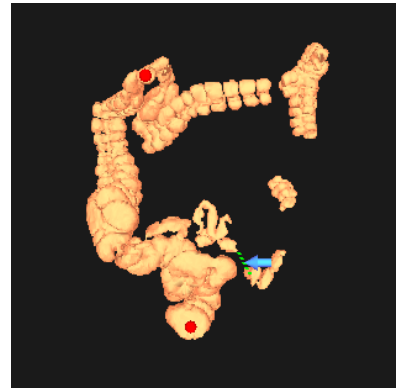

Segment Descending colon  
69.3 cm. - 76.5 cm.  
(Prone)



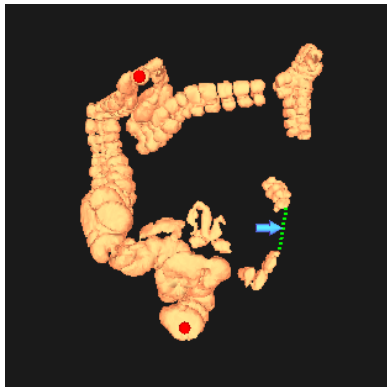

Segment Descending colon  
82.0 cm. - 90.3 cm.  
(Prone)



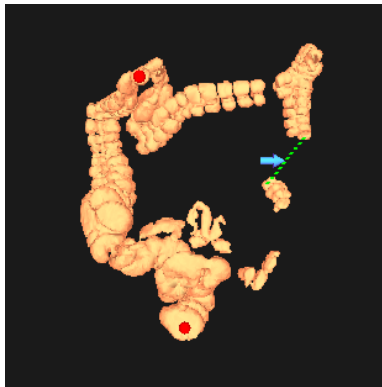

Segment Transverse colon  
104.3 cm. - 110.1 cm.  
(Prone)



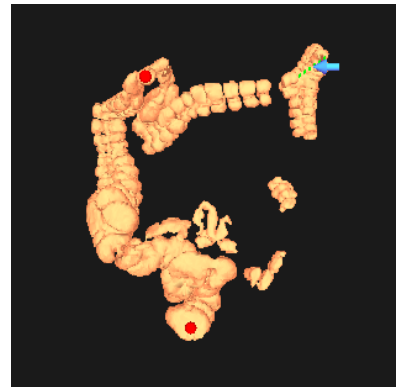

Segment Transverse colon  
112.7 cm. - 116.5 cm.  
(Prone)



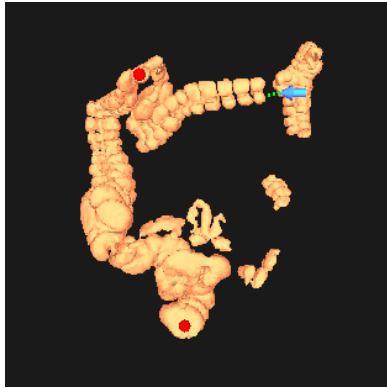

Segment Transverse colon  
118.7 cm. - 120.7 cm.  
(Prone)



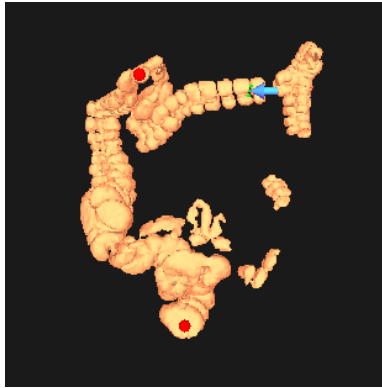

Segment Transverse colon  
123.1 cm. - 126.6 cm.  
(Prone)



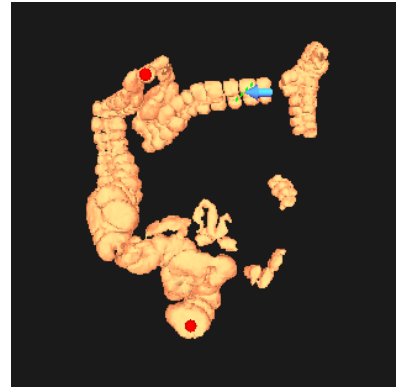

#### IMPRESSION

- Limited exam due to inadequate colonic distension shows no significant colonic polyps.

---

J. Richard Choi, ScD, MD