

## PATIENT INFORMATION:

Patient: WRAMC VC-298M  
Patient ID:  
Study Date: 4/7/2003  
Referring Physician: SMITH MILTON T

## INTRODUCTION:

A 71 year old male presents with:

### Screening

Others: 71yo WM here for enrollment into Virtual Colonoscopy protocol. Patient states doing well w/o change in BM, wt loss, blood in stool. Patient ave risk for colon cancer w/o FH of colonic polyps, colon ca or polyposis syndromes. Patient w/o positive stool guiac test or h/o iron def anemia w/in past 6 months. Patient has had no prior evaluations for colon cancer screening including normal colonoscopies w/in 10 yrs, and normal ACBE w/in past 5 yrs. Patient w/o h/o adenomatous polyps, colorectal cancer, IBD, HNPCC or FAPS. No h/o rectal bleeding, hematochezia, or unintentional wt loss w/in past 12 months. Patient has no contraindications for colonoscopy in general or to fleets prep.

## COLON FINDINGS:

(Supine) 3.8 x 0.0 mm round polyp identified in the transverse colon at 102.5 cm from rectum.

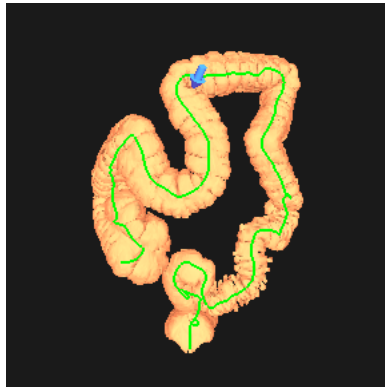

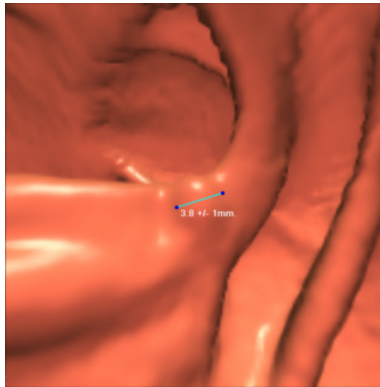

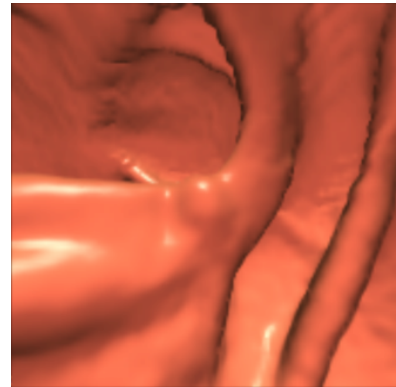

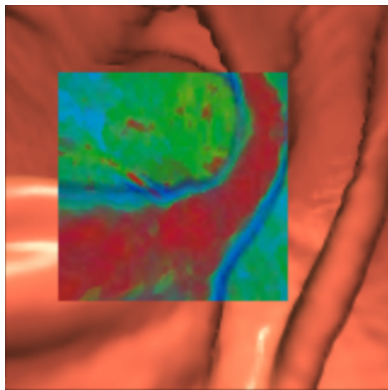

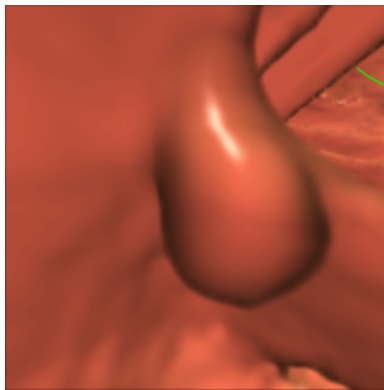

(Supine) 5.2 x 0.0 mm round polyp identified in the ascending colon at 129.7 cm from rectum.



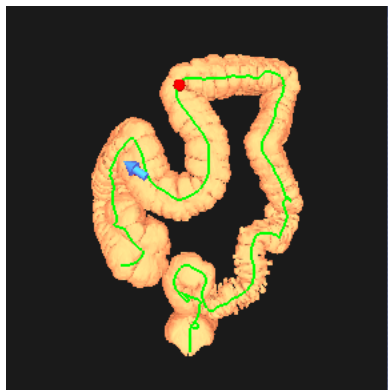

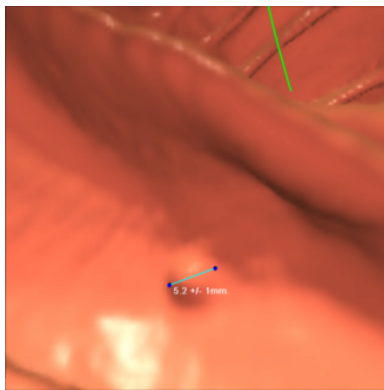

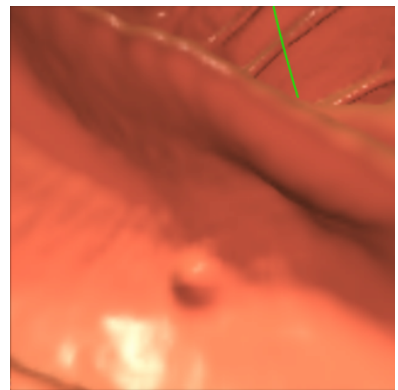

(Supine) Normal finding in the cecum at 161.2 cm from rectum.



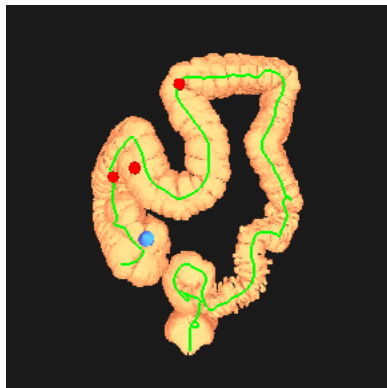

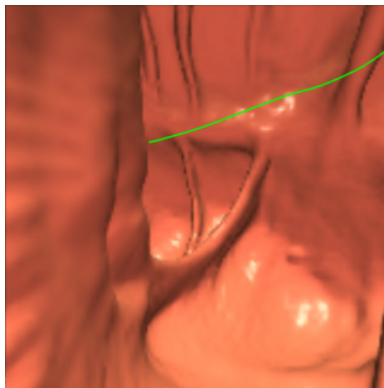

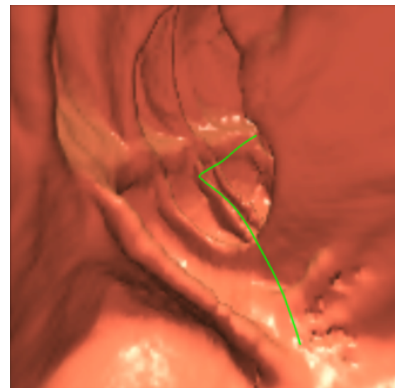

(Supine) 5.7 x 0.0 mm round polyp identified in the sigmoid at 15.0 cm from rectum.

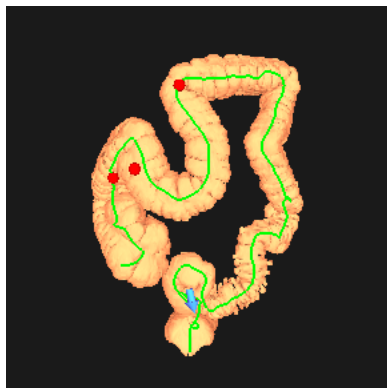

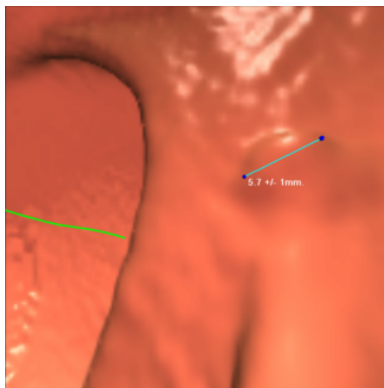

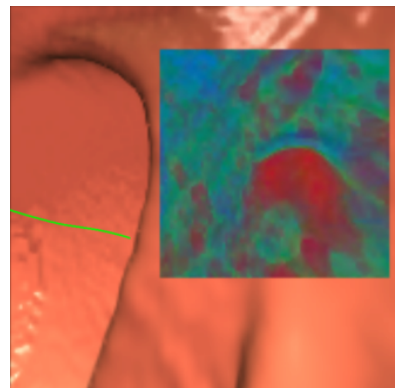

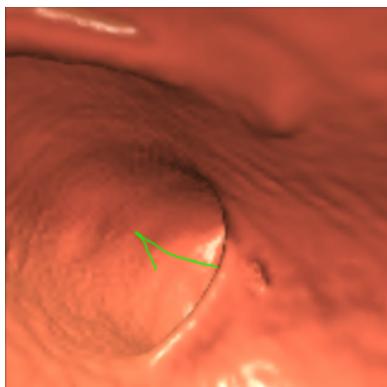

(Prone) 3.9 x 0.0 mm round polyp identified in the ascending colon at 143.0 cm from rectum.

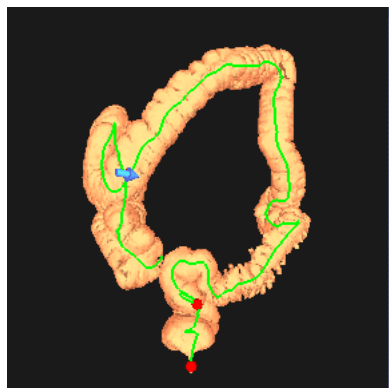

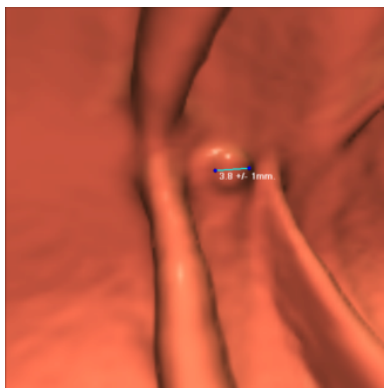

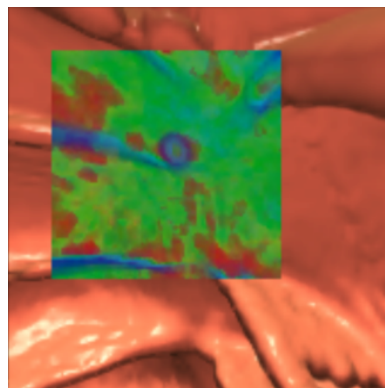

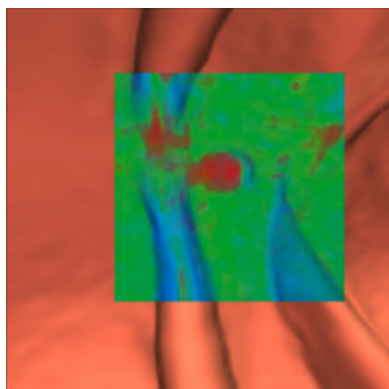

EXTRA-COLONIC FINDINGS:

Extra-Colonic Finding.  
Comments: - Large gallstone



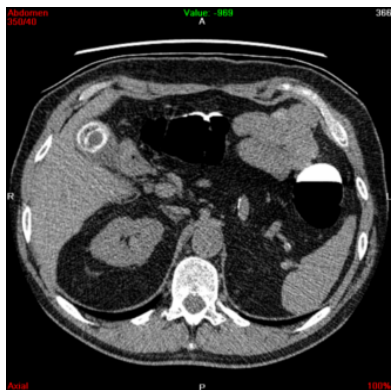

Extra-Colonic Finding.  
Comments: - Small hepatic cyst



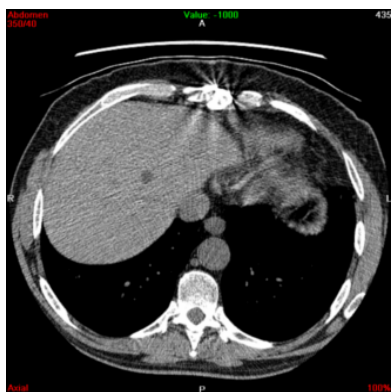

## IMPRESSION

- Multiple colonic polyps. Large gallstone and small liver cyst were incidentally noted.

J. Richard Choi, ScD, MD