

## PATIENT INFORMATION:

Patient: WRAMC VC-286M  
Patient ID:  
Study Date: 4/2/2003  
Referring Physician: I. HWANG

## INTRODUCTION:

A 71 year old female presents with:

### Screening

Others: 71yo WF here for enrollment into Virtual Colonoscopy protocol. Patient states doing well w/o change in BM, wt loss, blood in stool. Patient ave risk for colon cancer w/o FH of colonic polyps, colon ca or polyposis syndromes. Patient w/o positive stool guiac test or h/o iron def anemia w/in past 6 months. Patient has had no prior evaluations for colon cancer screening including normal colonoscopies w/in 10 yrs, and normal ACBE w/in past 5 yrs. Patient w/o h/o adenomatous polyps, colorectal cancer, IBD, HNPCC or FAPS. No h/o rectal bleeding, hematochezia, or unintentional wt loss w/in past 12 months. Patient not pregnant or breast feeding and has no contraindications for colonoscopy in general or to fleets prep.

## COLON FINDINGS:

(Supine) 8.3 x 0.0 mm round polyp identified in the rectum at 7.4 cm from rectum.

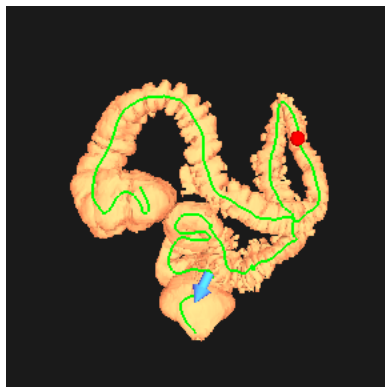

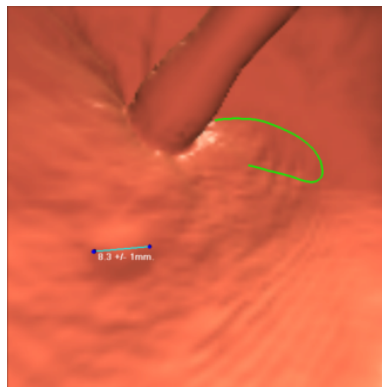

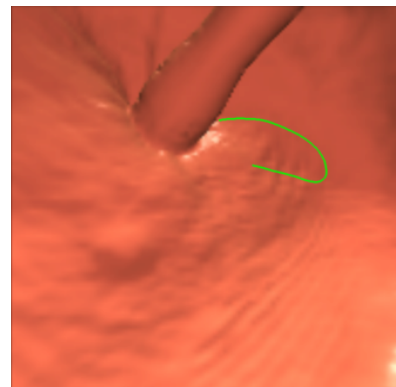

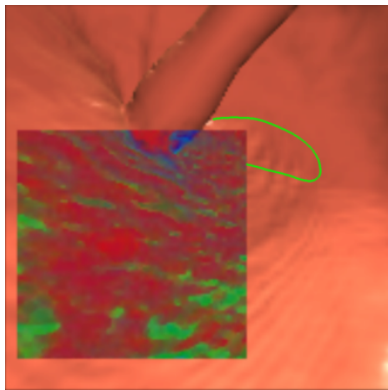

(Prone) 5.3 x 0.0 mm round polyp identified in the descending colon at 50.1 cm from rectum.



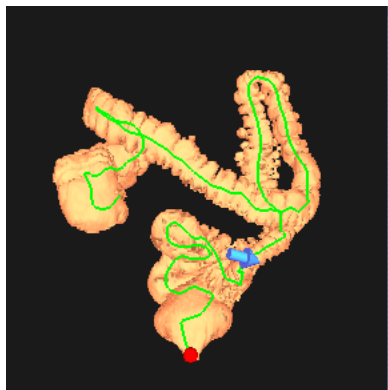

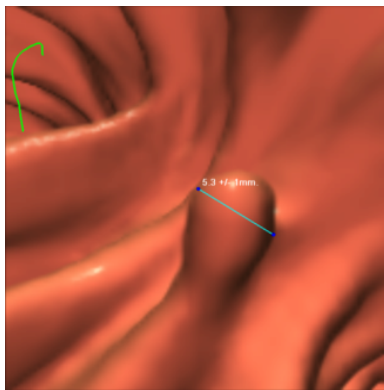

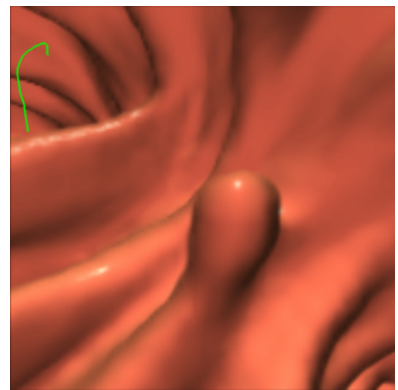

(Prone) 9.1 x 6.5 mm round polyp identified in the splenic flexure at 82.6 cm from rectum.



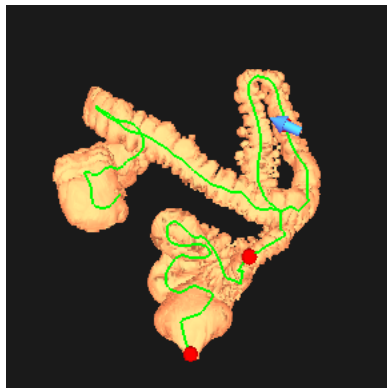

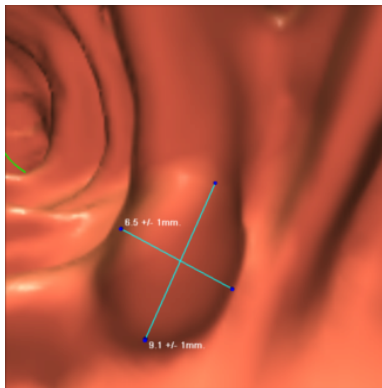

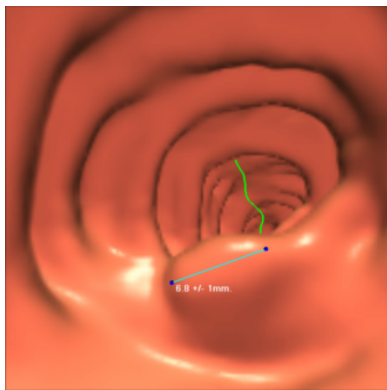

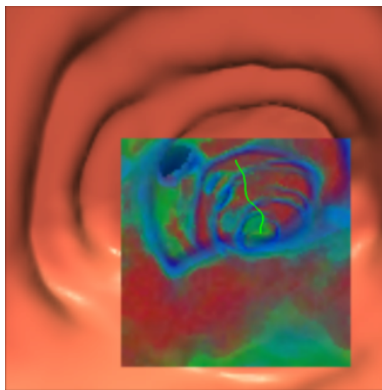

(Prone) Normal finding in the cecum at 143.6 cm from rectum.

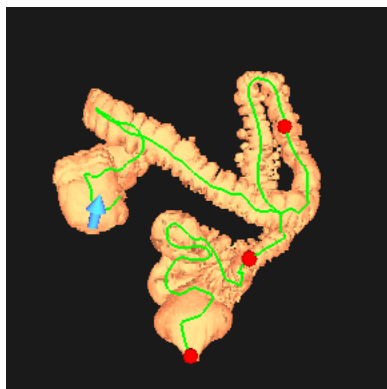

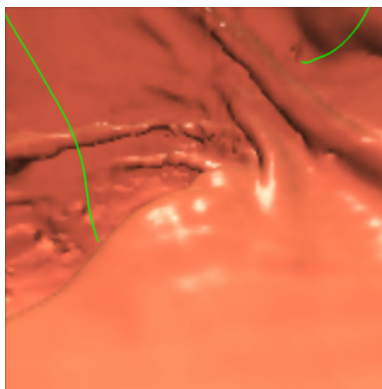

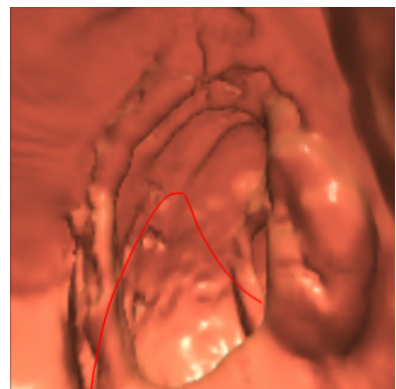

#### EXTRA-COLONIC FINDINGS:

Extra-Colonic Finding.  
Comments: - Common-bile duct stones



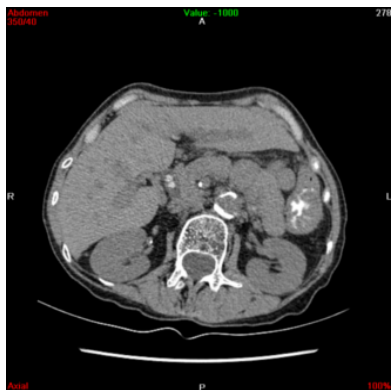

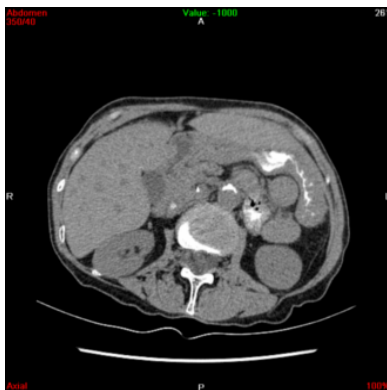

Extra-Colonic Finding.  
Comments: - Small ~3cm saccular aneurysm of infrarenal aorta



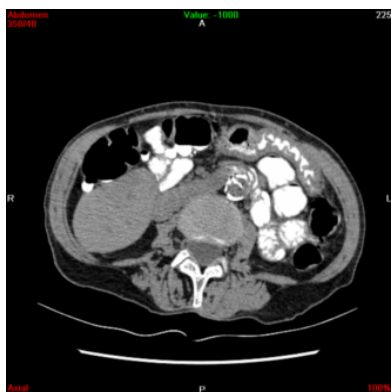

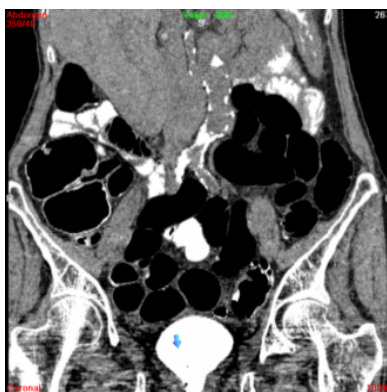

## IMPRESSION

- Multiple colonic polyps. Incidentally noted common bile duct stones and small saccular aneurysm of the abdominal aorta.

J. Richard Choi, ScD, MD