

PATIENT INFORMATION:

Patient: WRAMC VC-263M
Patient ID:
Study Date: 3/19/2003
Referring Physician: NAPIERKOWSKI JOHN J

INTRODUCTION:

A 50 year old male presents with:

Screening

Others: 50 yo AAM here for enrollment into Virtual Colonoscopy protocol. Patient states doing well w/o change in BM, wt loss, blood in stool. Patient ave risk for colon cancer w/o FH of colonic polyps, colon ca or polyposis syndromes. Patient w/o positive stool guiac test or h/o iron def anemia w/in past 6 months. Patient has had no prior evaluations for colon cancer screening including normal colonoscopies w/in 10 yrs, and normal ACBE w/in past 5 yrs. Patient w/o h/o adenomatous polyps, colorectal cancer, IBD, HNPCC or FAPS. No h/o rectal bleeding, hematochezia, or unintentional wt loss w/in past 12 months. Patient has no contraindications for colonoscopy in general or to fleets prep.

COLON FINDINGS:

(Supine) Normal finding in the cecum at 163.1 cm from rectum.



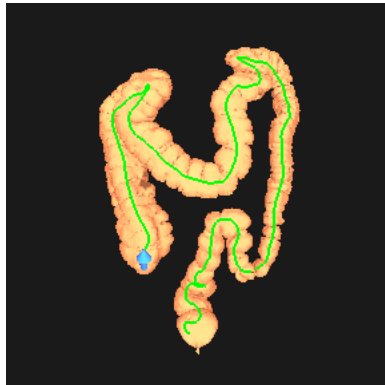

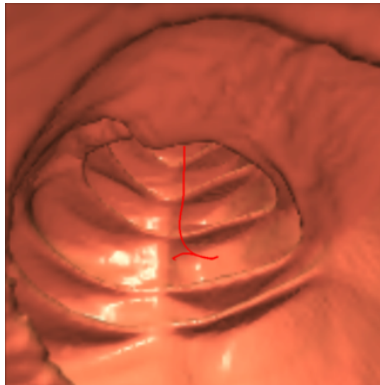

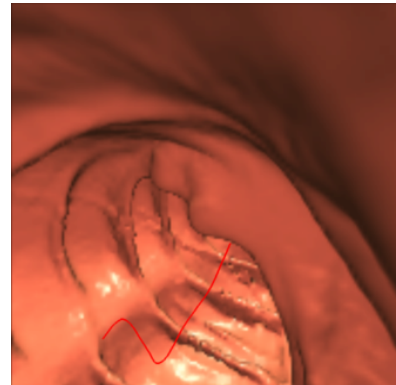

NON DISTENDED AREAS (distances measured from rectum):

Segment Sigmoid
42.9 cm. - 44.3 cm.
(Supine)



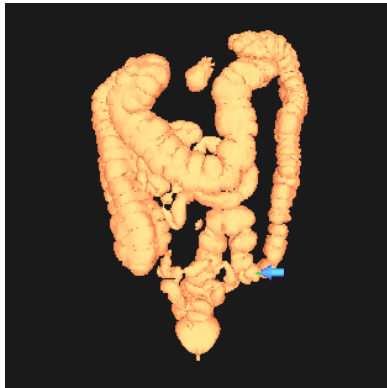

IMPRESSION

- No significant colonic polyps seen.

J. Richard Choi, ScD, MD