

## PATIENT INFORMATION:

Patient: WRAMC VC-250M  
Patient ID:  
Study Date: 3/14/2003  
Referring Physician: HWANG INKU

## INTRODUCTION:

A 54 year old female presents with:

### Screening

Others: 54 yo WF here for enrollment into Virtual Colonoscopy protocol. Patient states doing well w/o change in BM, wt loss, blood in stool. Patient ave risk for colon cancer w/o FH of colonic polyps, colon ca or polyposis syndromes. Patient w/o positive stool guaiac test or h/o iron def anemia w/in past 6 months. Patient has had no prior evaluations for colon cancer screening including normal colonoscopies w/in 10 yrs, and normal ACBE w/in past 5 yrs. Patient w/o h/o adenomatous polyps, colorectal cancer, IBD, HNPCC or FAPS. No h/o rectal bleeding, hematochezia, or unintentional wt loss w/in past 12 months. Patient not pregnant or breast feeding and has no contraindications for colonoscopy in general or to fleets prep.

## COLON FINDINGS:

(Supine) 12.9 x 5.8 mm round polyp identified in the ascending colon at 130.9 cm from rectum.

Comments: - flat polyp hepatic flexure on both supine and prone 11 x 5 mm.





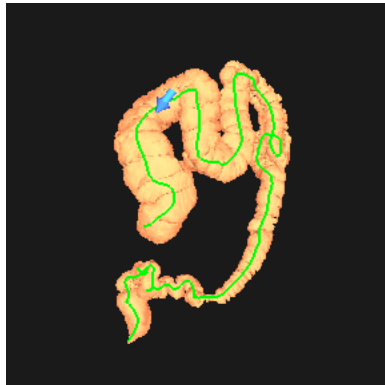

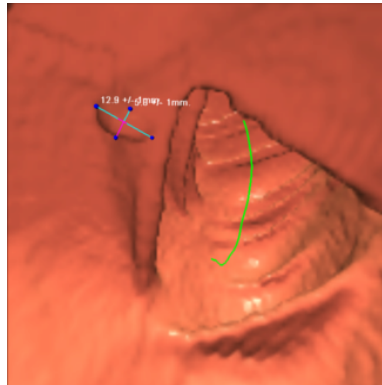

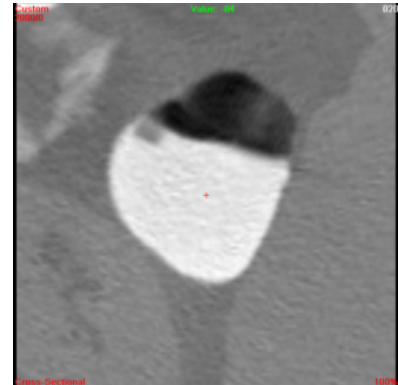

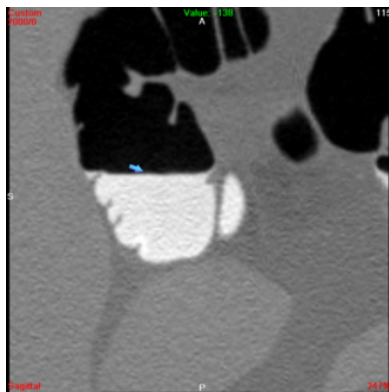

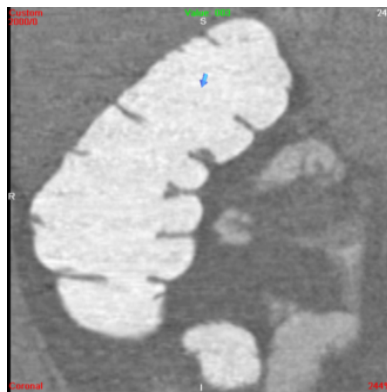

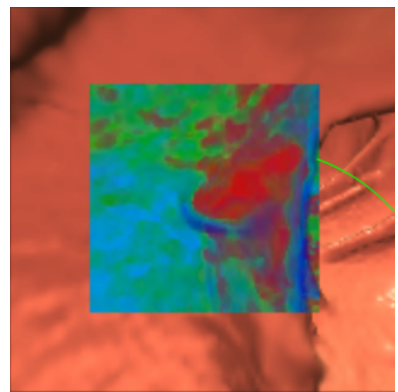

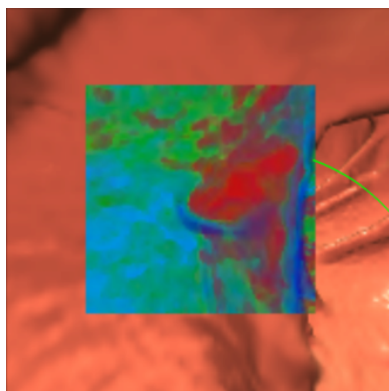

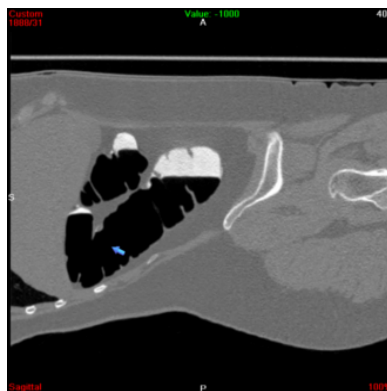

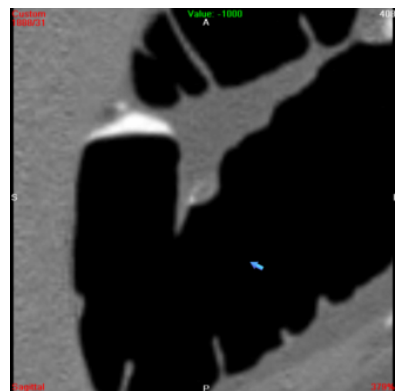

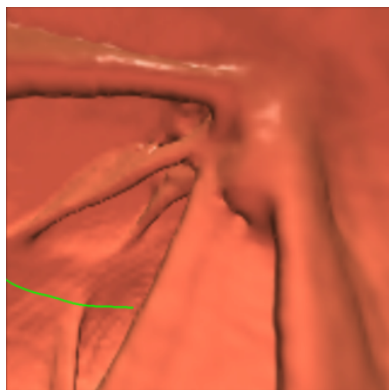

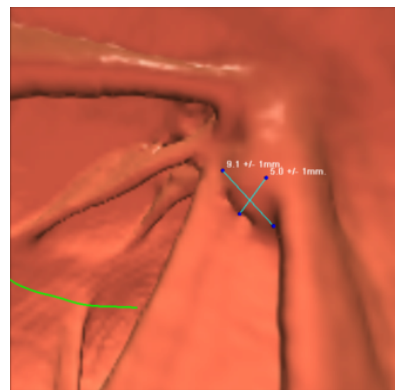

(Supine) Normal finding in the cecum at 148.7 cm from rectum.  
Comments: - cecum



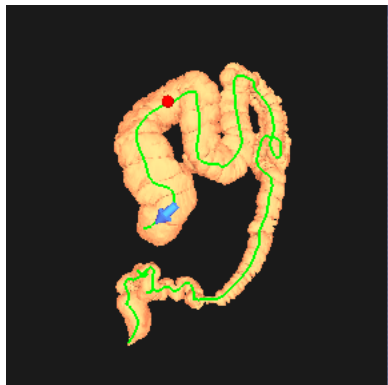

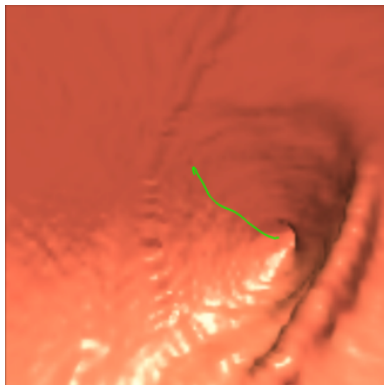

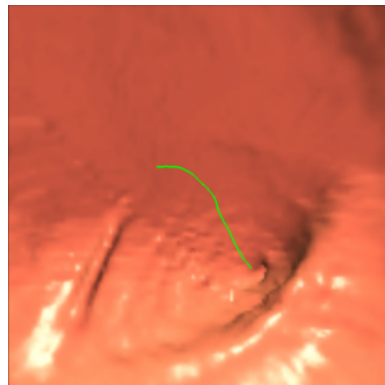

#### IMPRESSION

- Nondiagnostic in sigmoid. 11 mm polyp in hepatic flexure. No extracolonic findings.

---

Irwin M. Feuerstein, MD