

**PATIENT INFORMATION:**

---

Patient: WRAMC VC-241M  
Patient ID:  
Study Date: 3/10/2003  
Referring Physician: HWANG INKU

**INTRODUCTION:**

---

A 59 year old male presents with:

Screening

Others: 58 yo WM here for enrollment into Virtual Colonoscopy protocol. Patient states doing well w/o change in BM, wt loss, blood in stool. Patient ave risk for colon cancer w/o FH of colonic polyps, colon ca or polyposis syndromes. Patient w/o positive stool guiac test or h/o iron def anemia w/in past 6 months. Patient has had no prior evaluations for colon cancer screening including normal colonoscopies w/in 10 yrs, and normal ACBE w/in past 5 yrs. Patient w/o h/o adenomatous polyps, colorectal cancer, IBD, HNPCC or FAPS. No h/o rectal bleeding, hematochezia, or unintentional wt loss w/in past 12 months. Patient has no contraindications for colonoscopy in general or to fleets prep.

**COLON FINDINGS:**

---

(Supine) 21.9 x 14.6 mm round polyp identified in the sigmoid at 12.3 cm from rectum.





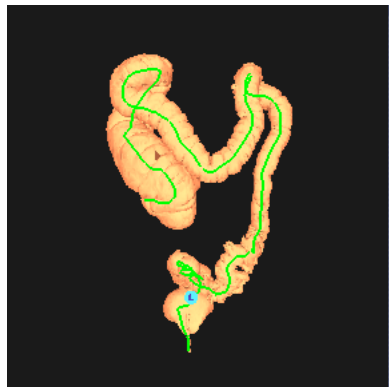

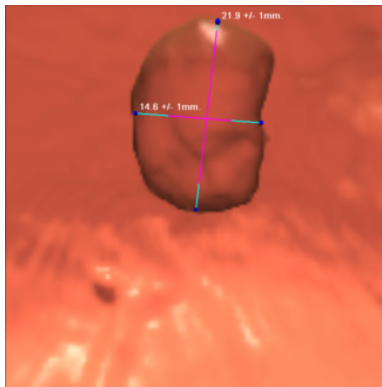

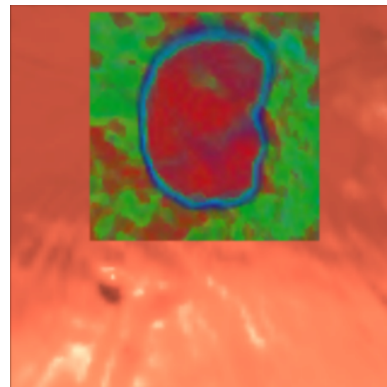

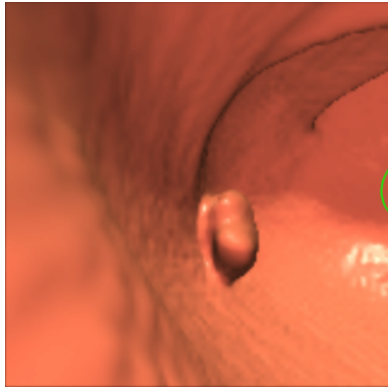

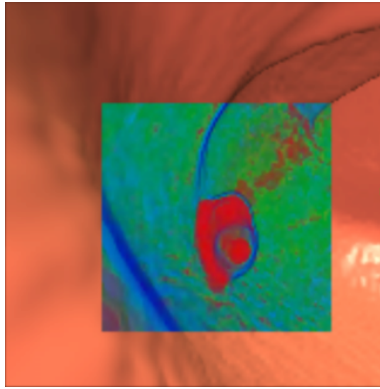

(Supine) Normal finding in the cecum at 160.4 cm from rectum.



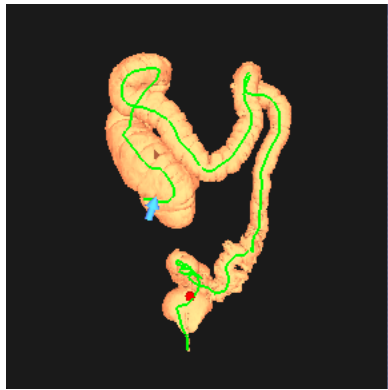

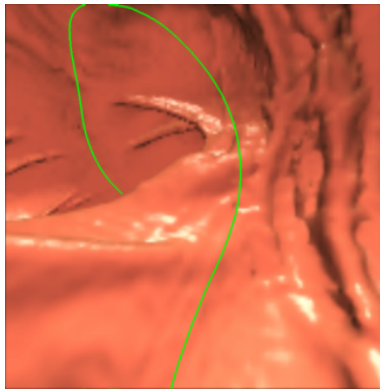

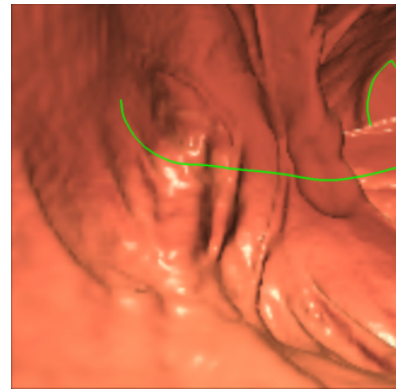

## IMPRESSION

- Large pedunculated, lobulated polyp in the rectum.

J. Richard Choi, ScD, MD