

PATIENT INFORMATION:

Patient: WRAMC VC-239M
Patient ID:
Study Date: 3/7/2003
Referring Physician: HWANG INKU

INTRODUCTION:

A 60 year old male presents with:

Screening

Others: 60 yo WM here for enrollment into Virtual Colonoscopy protocol. Patient states doing well w/o change in BM, wt loss, blood in stool. Patient ave risk for colon cancer w/o FH of colonic polyps, colon ca or polyposis syndromes. Patient w/o positive stool guiac test or h/o iron def anemia w/in past 6 months. Patient has had no prior evaluations for colon cancer screening including normal colonoscopies w/in 10 yrs, and normal ACBE w/in past 5 yrs. Patient w/o h/o adenomatous polyps, colorectal cancer, IBD, HNPCC or FAPS. No h/o rectal bleeding, hematochezia, or unintentional wt loss w/in past 12 months. Patient has no contraindications for colonoscopy in general or to fleets prep.

COLON FINDINGS:

(Supine) Normal finding in the cecum at 237.1 cm from rectum.

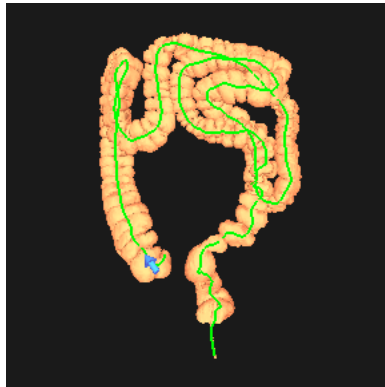

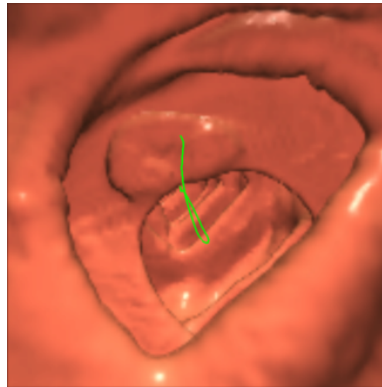

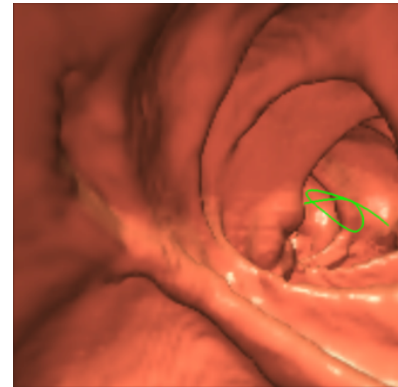

(Supine) 6.5 x 0.0 mm round polyp identified in the transverse colon at 156.1 cm from rectum.

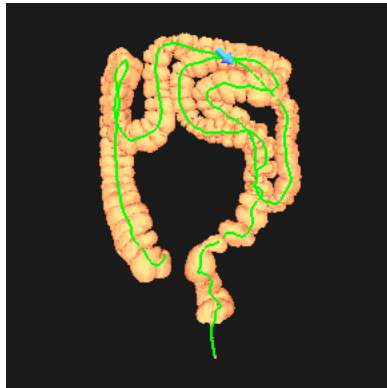

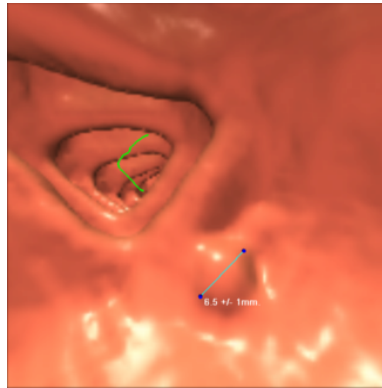

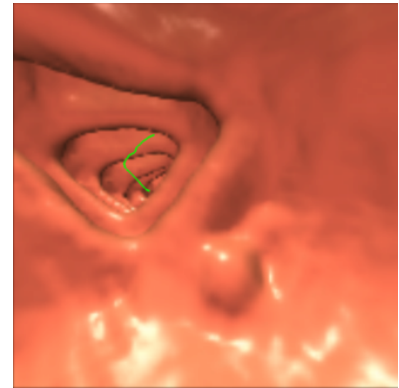

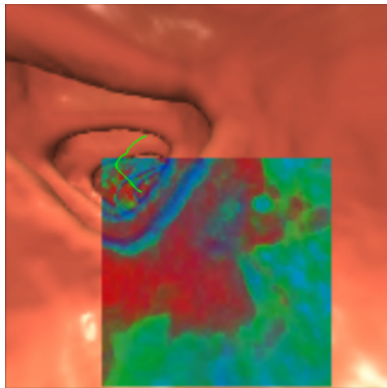

NON DISTENDED AREAS (distances measured from rectum):

Segment Sigmoid
46.7 cm. - 48.7 cm.
(Supine)



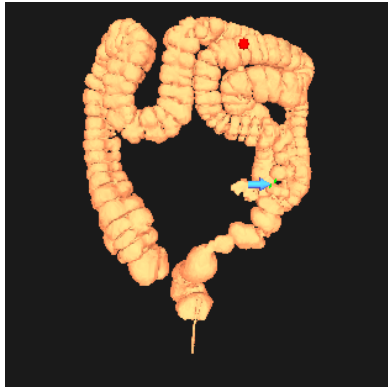

Segment Transverse colon
121.9 cm. - 139.8 cm.
(Prone)



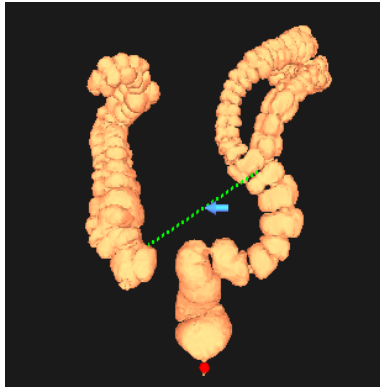

IMPRESSION

- 5mm sessile polyp in the transverse colon.

J. Richard Choi, ScD, MD