

#### PATIENT INFORMATION:

Patient: WRAMC VC-213M  
Patient ID:  
Study Date: 2/21/2003  
Referring Physician: HWANG INKU

#### INTRODUCTION:

A 60 year old male presents with:

##### Screening

Others: 61 yo WM here for enrollment into Virtual Colonoscopy protocol. Patient states doing well w/o change in BM, wt loss, blood in stool. Patient ave risk for colon cancer w/o FH of colonic polyps, colon ca or polyposis syndromes. Patient w/o positive stool guiac test or h/o iron def anemia w/in past 6 months. Patient has had no prior evaluations for colon cancer screening including normal colonoscopies w/in 10 yrs, and normal ACBE w/in past 5 yrs. Patient w/o h/o adenomatous polyps, colorectal cancer, IBD, HNPCC or FAPS. No h/o rectal bleeding, hematochezia, or unintentional wt loss w/in past 12 months. Patient has no contraindications for colonoscopy in general or to fleets prep.

#### COLON FINDINGS:

(Supine) 9.5 x 7.8 mm round polyp identified in the rectum at 14.7 cm from rectum.



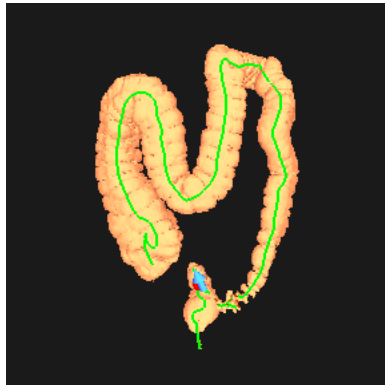

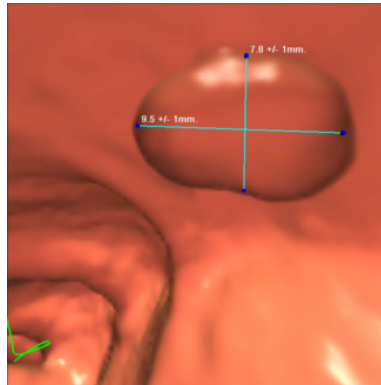

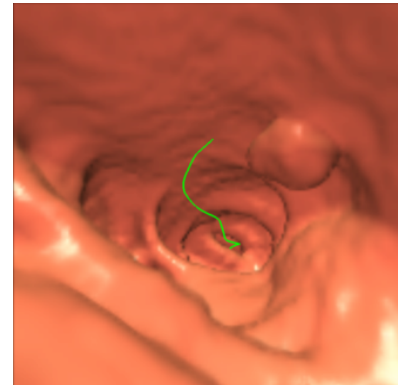

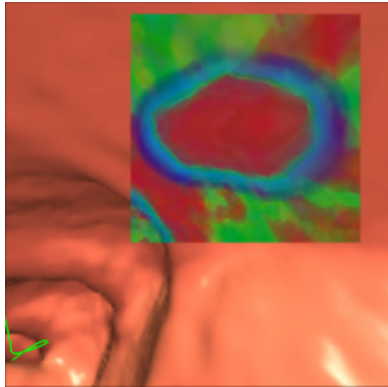

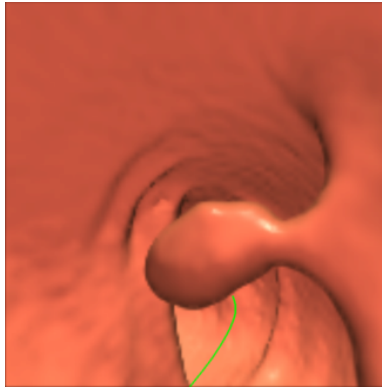

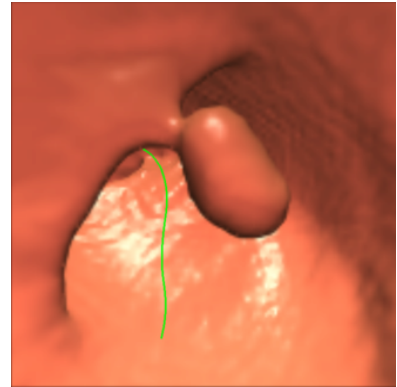

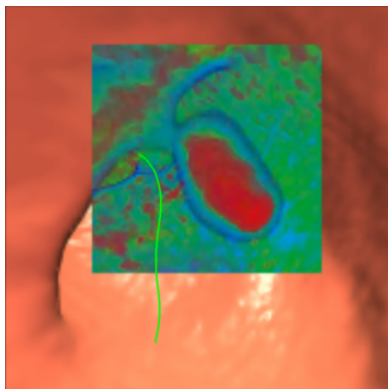

(Supine) 4.3 x 0.0 mm round polyp identified in the descending colon at 57.2 cm from rectum.



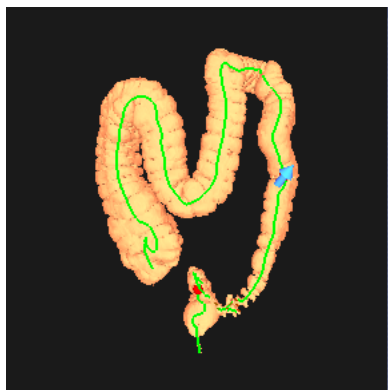

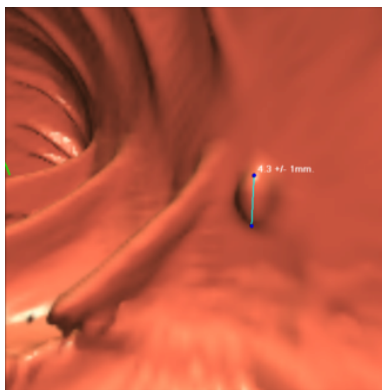

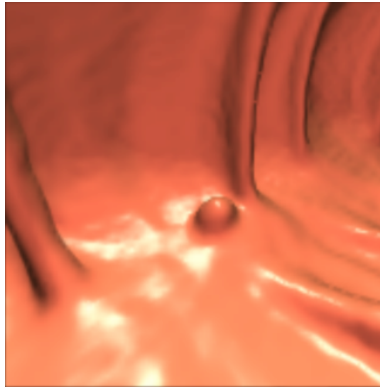

(Prone) Normal finding in the cecum at 151.4 cm from rectum.



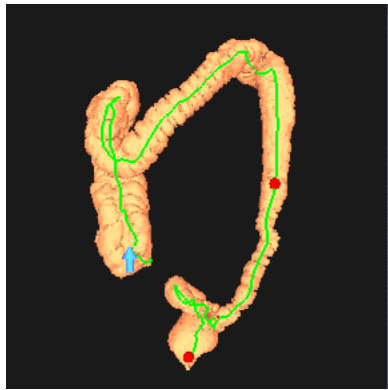

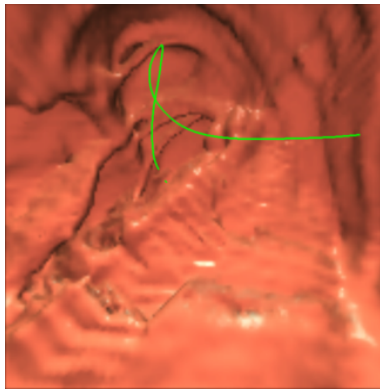

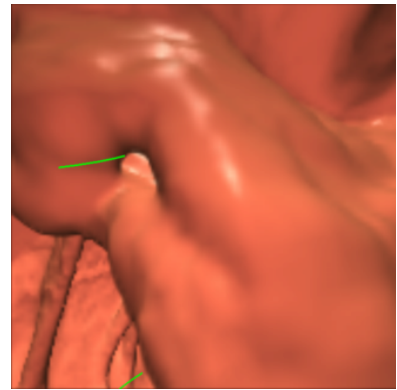

#### EXTRA-COLONIC FINDINGS:

Extra-colonic finding.  
Comments: - Probable hepatic cyst



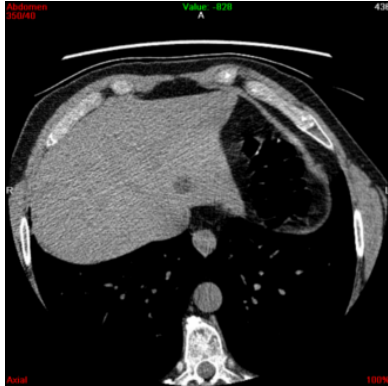

**NON DISTENDED AREAS (distances measured from rectum):**

Segment Sigmoid  
24.8 cm. - 29.3 cm.  
(Supine)



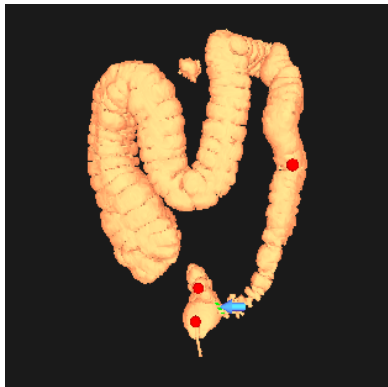

Segment Sigmoid  
35.9 cm. - 38.2 cm.  
(Supine)



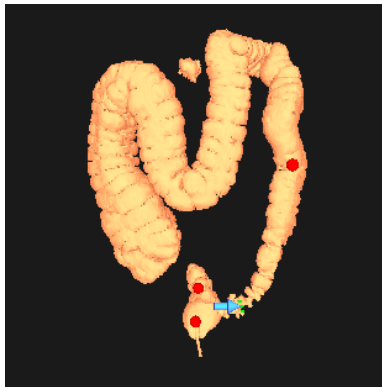

Segment Sigmoid  
29.6 cm. - 30.4 cm.  
(Prone)



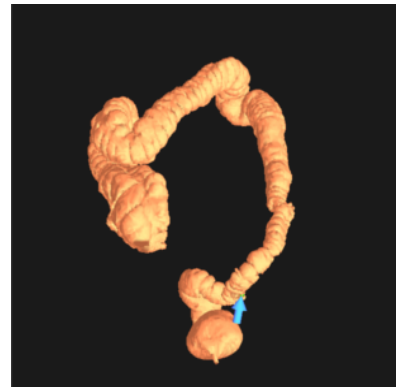

**OTHER FINDINGS:**

- 1.5 x 0.0 cm right lobe anterior segment liver cyst

## IMPRESSION

---

- 10mm pedunculated polyp in the rectum and 5mm sessile polyp in the descending colon.  
Incidentally noted lesions in the liver likely representing cysts.

---

J. Richard Choi, ScD, MD