

**PATIENT INFORMATION:**

---

Patient: WRAMC VC-174M  
Patient ID:  
Study Date: 1/10/2003  
Referring Physician: SMITH MILTON T

**INTRODUCTION:**

---

A 50 year old male presents with:

Screening

Others: 50 yo AAM here for enrollment into Virtual Colonoscopy protocol. Patient states doing well w/o change in BM, wt loss, blood in stool. Patient ave risk for colon cancer w/o FH of colonic polyps, colon ca or polyposis syndromes. Patient w/o positive stool guiac test or h/o iron def anemia w/in past 6 months. Patient has had no prior evaluations for colon cancer screening including normal colonoscopies w/in 10 yrs, and normal ACBE w/in past 5 yrs. Patient w/o h/o adenomatous polyps, colorectal cancer, IBD, HNPCC or FAPS. No h/o rectal bleeding, hematochezia, or unintentional wt loss w/in past 12 months. Patient has no contraindications for colonoscopy in general or to fleets prep.

**COLON FINDINGS:**

---

(Supine) Normal finding in the rectum at 5.1 cm from rectum.  
Comments: - Non-distended area.



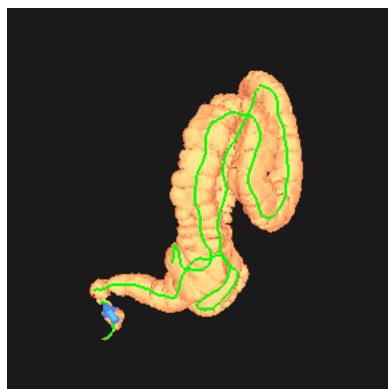

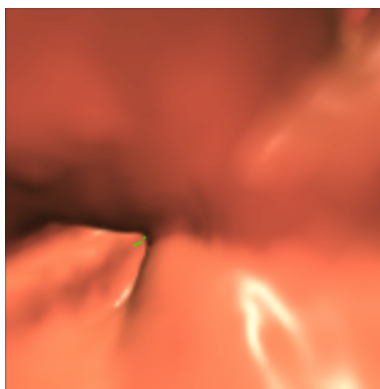

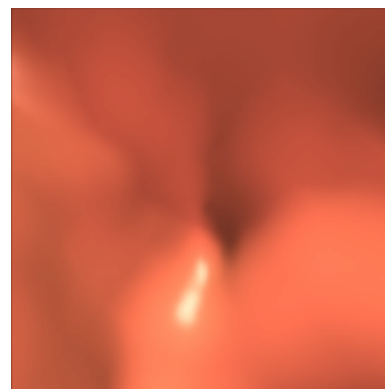

(Supine) Normal finding in the cecum at 148.2 cm from rectum.  
Comments: - Normal cecum



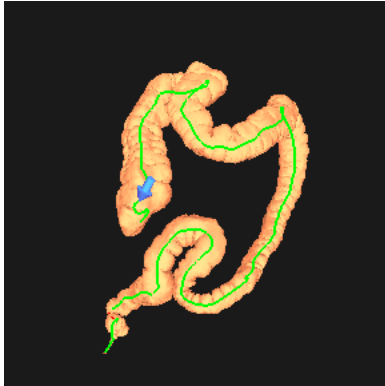

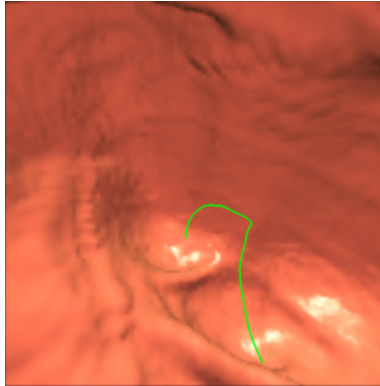

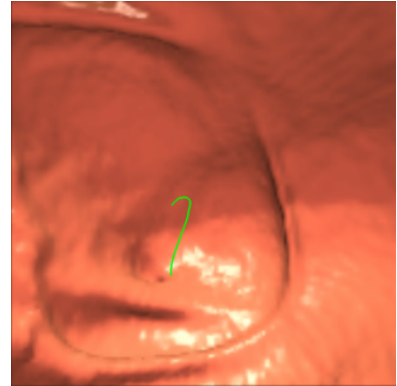

**NON DISTENDED AREAS (distances measured from rectum):**

Segment Sigmoid  
7.7 cm. - 9.4 cm.  
(Supine)



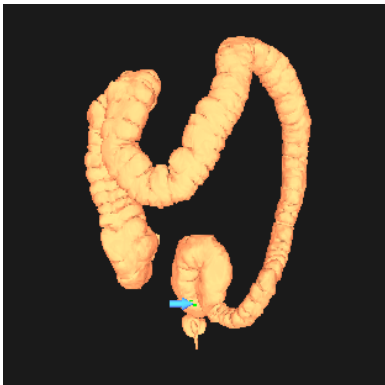

**IMPRESSION**

- Negative

---

Irwin M. Feuerstein, MD