

**PATIENT INFORMATION:**

---

Patient: WRAMC VC-159M  
Patient ID:  
Study Date: 12/18/2002  
Referring Physician: HWANG INKU

**INTRODUCTION:**

---

A 70 year old male presents with:

Screening

Others: 70 yo WM here for enrollment into Virtual Colonoscopy protocol. Patient states doing well w/o change in BM, wt loss, blood in stool. Patient ave risk for colon cancer w/o FH of colonic polyps, colon ca or polyposis syndromes. Patient w/o positive stool guiac test or h/o iron def anemia w/in past 6 months. Patient has had no prior evaluations for colon cancer screening including normal colonoscopies w/in 10 yrs, and normal ACBE w/in past 5 yrs. Patient w/o h/o adenomatous polyps, colorectal cancer, IBD, HNPCC or FAPS. No h/o rectal bleeding, hematochezia, or unintentional wt loss w/in past 12 months. Patient has no contraindications for colonoscopy in general or to fleets prep.

**COLON FINDINGS:**

---

(Supine) 4.6 x 0.0 mm round polyp identified in the rectum at 11.0 cm from rectum.

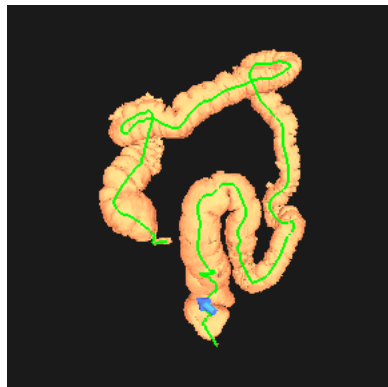

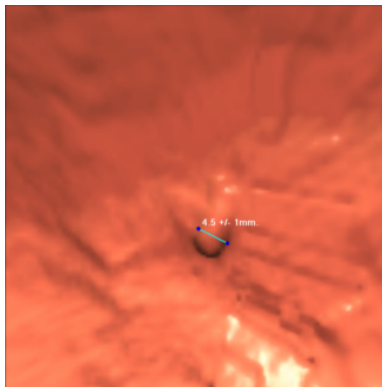

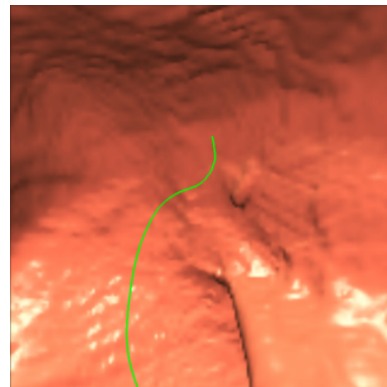

(Supine) 7.8 x 0.0 mm round polyp identified in the sigmoid at 19.9 cm from rectum.

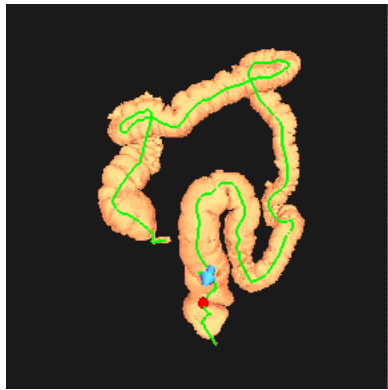

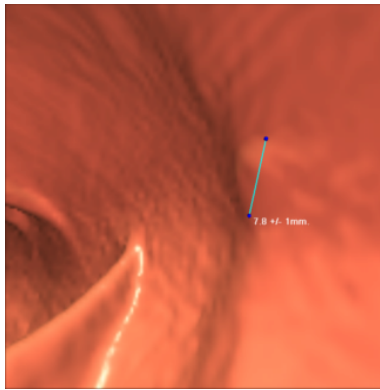

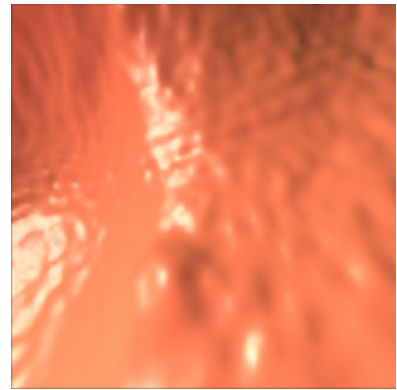

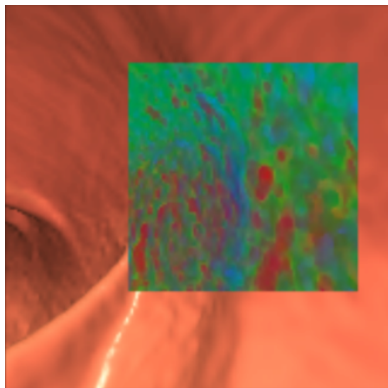

(Supine) 4.6 x 0.0 mm round polyp identified in the cecum at 151.6 cm from rectum.

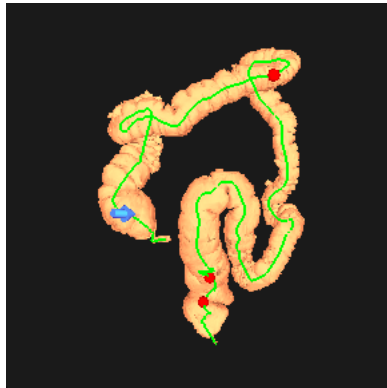

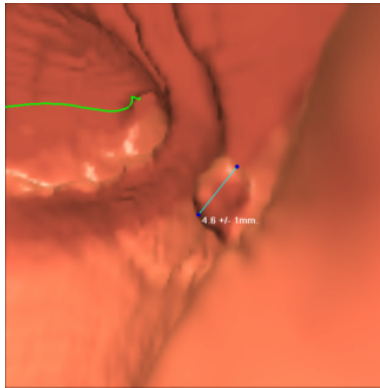

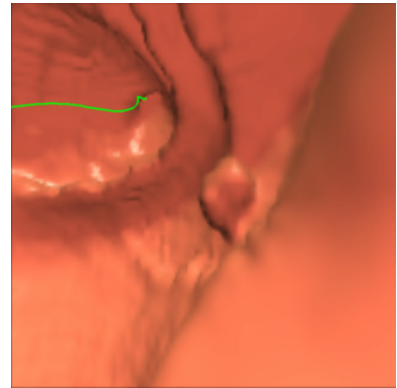

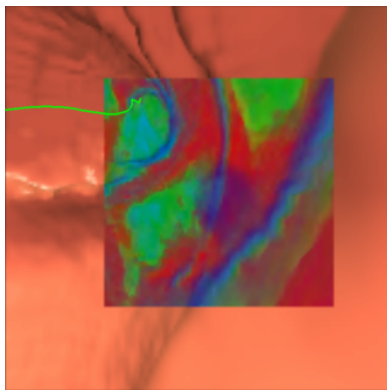

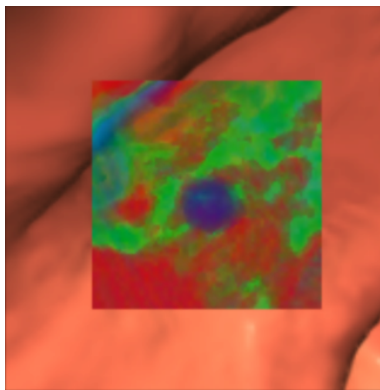

EXTRA-COLONIC FINDINGS:

Extra-colonic finding.  
Comments: - Gallstones



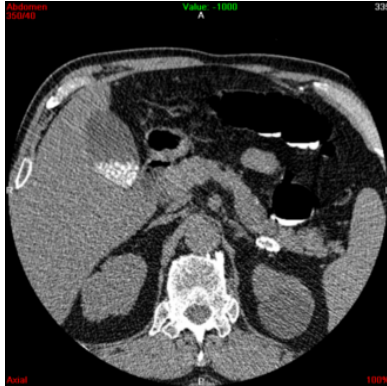

Extra-colonic finding.  
Comments: - Left renal cyst



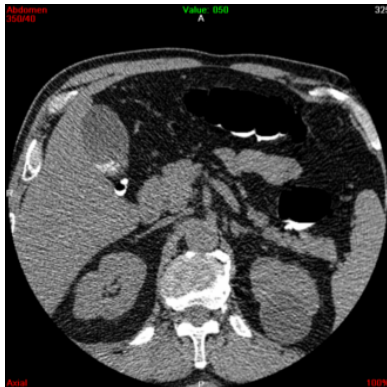

#### OTHER FINDINGS:

- Gallstones
- 3.0 x 0.0 cm left upper pole renal cyst

#### IMPRESSION

- Multiple colonic polyps seen in rectum, sigmoid colon, and cecum. Incidentally noted gallstones and left renal cyst.

---

J. Richard Choi, ScD, MD