

PATIENT INFORMATION:

Patient: WRAMC VC-138M
Patient ID:
Study Date: 11/25/2002
Referring Physician: HWANG INKU

INTRODUCTION:

A 78 year old male presents with:

Screening

Others: 79 yo AA male here for enrollment into Virtual Colonoscopy protocol. Patient states doing well w/o change in BM, wt loss, blood in stool. Patient ave risk for colon cancer w/o FH of colonic polyps, colon ca or polyposis syndromes. Patient w/o positive stool guiac test or h/o iron def anemia w/in past 6 months. Patient has had no prior evaluations for colon cancer screening including normal colonoscopies w/in 10 yrs, and normal ACBE w/in past 5 yrs. Patient w/o h/o adenomatous polyps, colorectal cancer, IBD, HNPCC or FAPS. No h/o rectal bleeding, hematochezia, or unintentional wt loss w/in past 12 months. Patient has no contraindications for colonoscopy in general or to fleets prep.

COLON FINDINGS:

(Supine) Normal finding in the cecum at 187.2 cm from rectum.

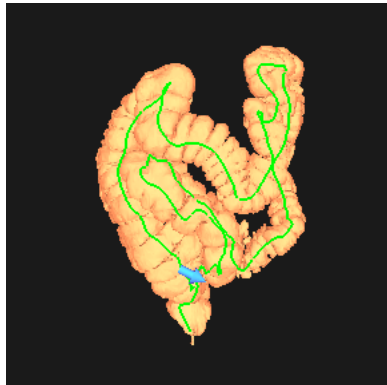

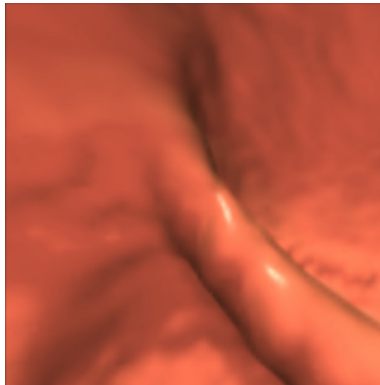

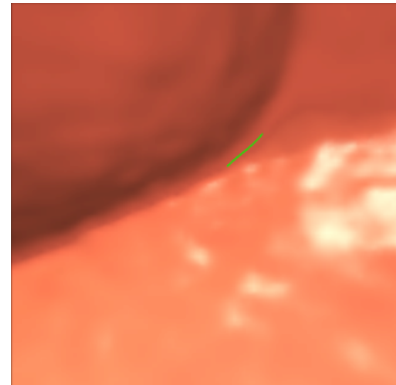

(Supine) 6.5 x 0.0 mm round polyp identified in the ascending colon at 164.7 cm from rectum.

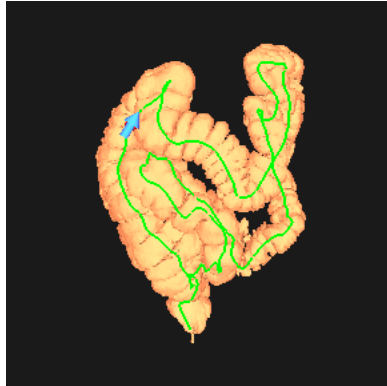

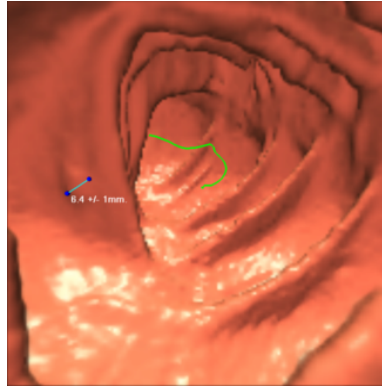

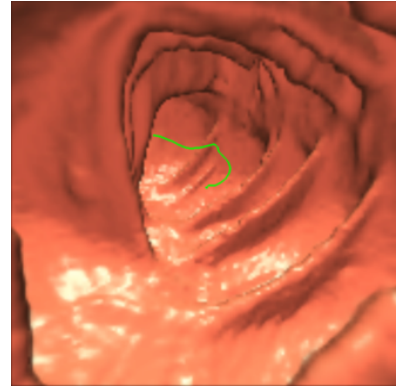

EXTRA-COLONIC FINDINGS:

Extra-colonic finding.
Comments: - Large left sided hydrocele.

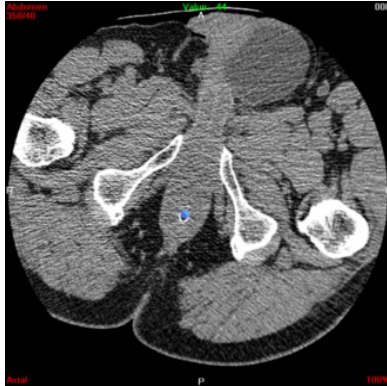

Extra-colonic finding.
Comments: - Large left renal cyst/



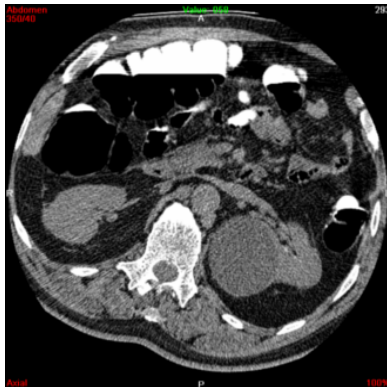

NON DISTENDED AREAS (distances measured from rectum):

Segment Descending colon
77.7 cm. - 89.8 cm.
(Prone)



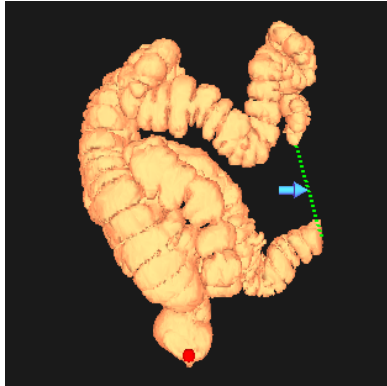

OTHER FINDINGS:

- 6.0 x 0.0 cm left middle renal cyst
- Miscellaneous other : Large left hydrocele.

IMPRESSION

- 6mm flat polyp in the ascending colon. There is also a large left renal cyst and a large hydrocele in the left scrotum.

J. Richard Choi, ScD, MD