

PATIENT INFORMATION:

Patient: WRAMC VC-103M
Patient ID:
Study Date: 10/25/2002
Referring Physician: HWANG INKU

INTRODUCTION:

A 52 year old male presents with:

Screening

Others: 52 yo WM here for enrollment into Virtual Colonoscopy protocol. Patient states doing well w/o change in BM, wt loss, blood in stool. Patient ave risk for colon cancer w/o FH of colonic polyps, colon ca or polyposis syndromes. Patient w/o positive stool guiac test or h/o iron def anemia w/in past 6 months. Patient has had no prior evaluations for colon cancer screening including normal colonoscopies w/in 10 yrs, and normal ACBE w/in past 5 yrs. Patient w/o h/o adenomatous polyps, colorectal cancer, IBD, HNPCC or FAPS. No h/o rectal bleeding, hematochezia, or unintentional wt loss w/in past 12 months. Patient has no contraindications for colonoscopy in general or to fleets prep.

COLON FINDINGS:

(Supine) 9.6 x 7.8 mm flat polyp identified in the rectum at 15.8 cm from rectum.

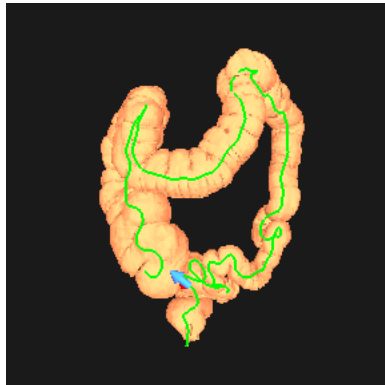

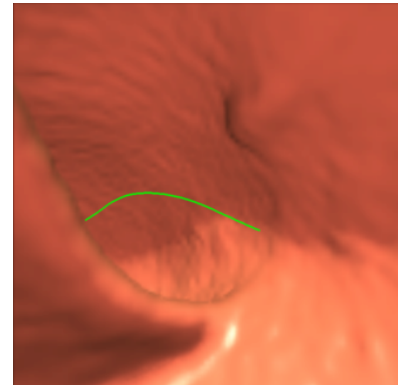

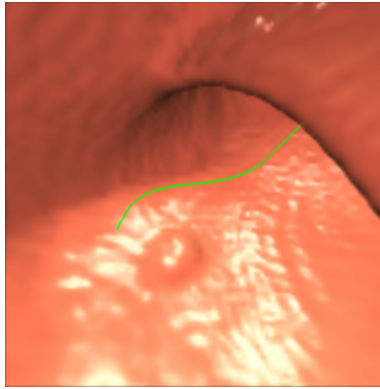

(Supine) 7.1 x 5.0 mm round polyp identified in the sigmoid at 34.9 cm from rectum.



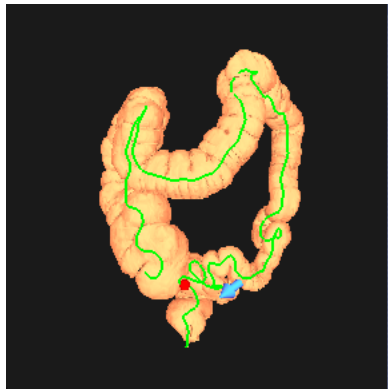

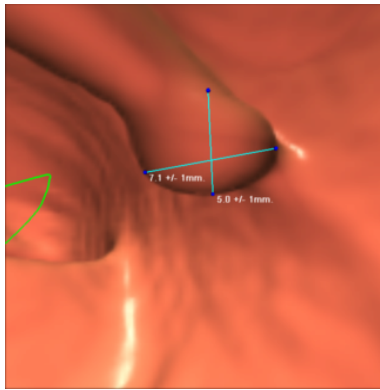

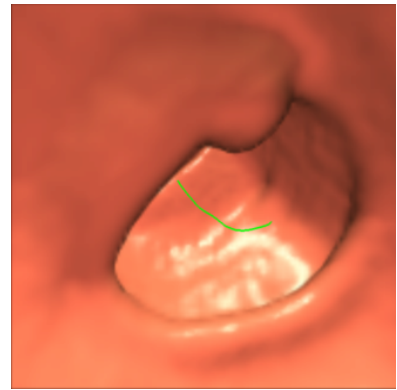

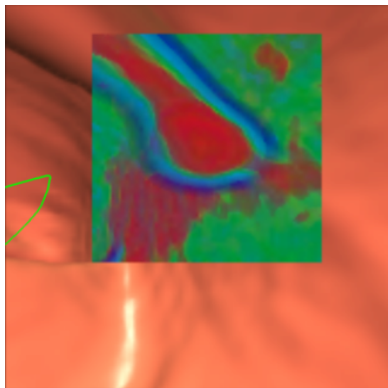

(Supine) Normal finding in the transverse colon at 88.6 cm from rectum.



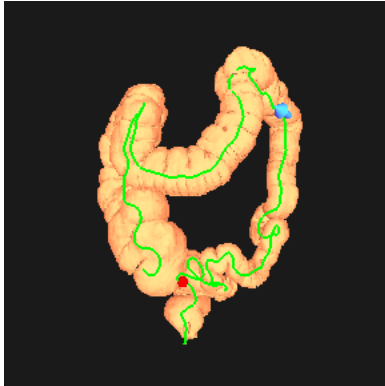

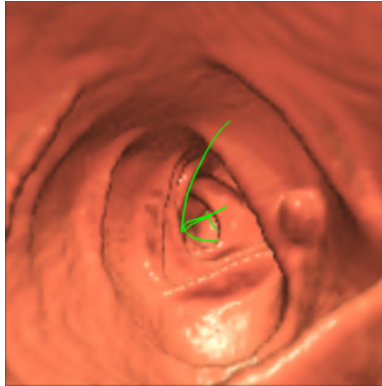

(Supine) 7.5 x 0.0 mm round polyp identified in the ascending colon at 150.5 cm from rectum.



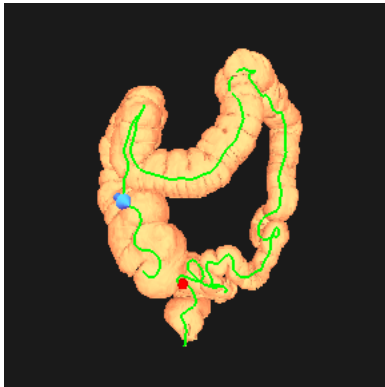

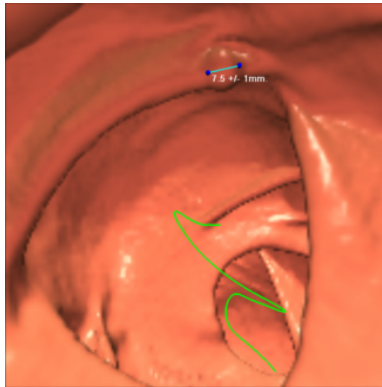

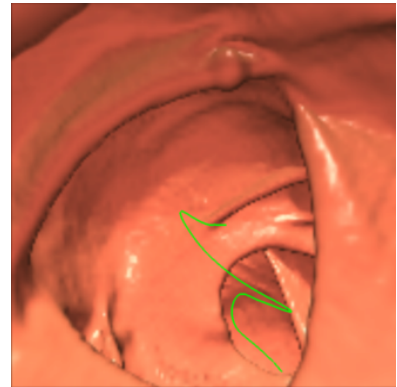

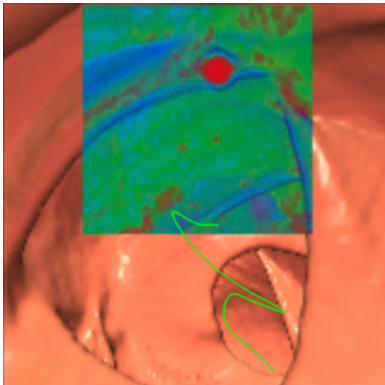

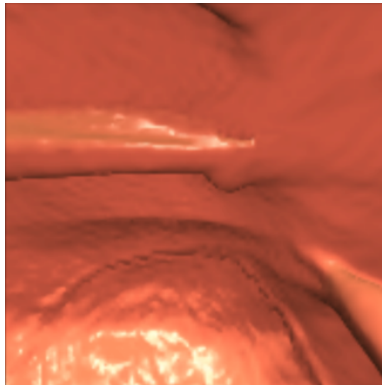

(Supine) Normal finding in the cecum at 161.4 cm from rectum.



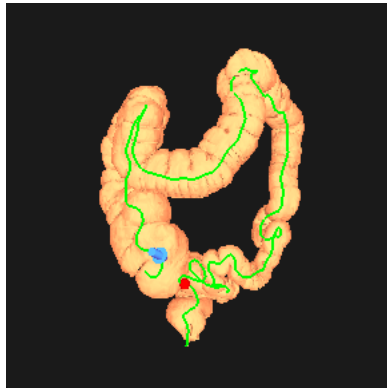

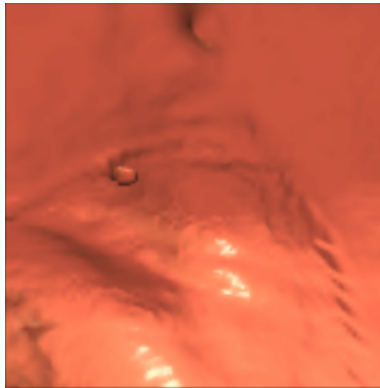

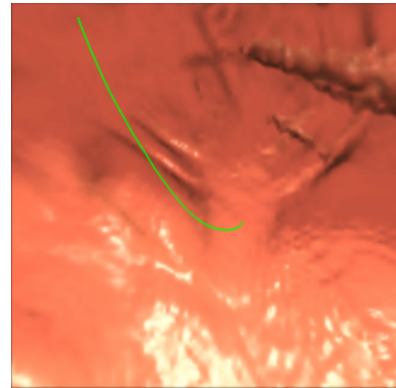

IMPRESSION

- 10mm flat polyp in rectum. 7mm pedunculated polyp in sigmoid colon. 8mm sessile polyp in ascending colon.

J. Richard Choi, ScD, MD