

## PATIENT INFORMATION:

Patient: WRAMC VC-408M  
Patient ID:  
Study Date: 5/30/2003  
Referring Physician: HWANG INKU

## INTRODUCTION:

A 56 year old male presents with:

### Screening

Others: 56 yo WM here for enrollment into Virtual Colonoscopy protocol. Patient states doing well w/o change in BM, wt loss, blood in stool. Patient ave risk for colon cancer w/o FH of colonic polyps, colon ca or polyposis syndromes. Patient w/o positive stool guiac test or h/o iron def anemia w/in past 6 months. Patient has had no prior evaluations for colon cancer screening including normal colonoscopies w/in 10 yrs, and normal ACBE w/in past 5 yrs. Patient w/o h/o adenomatous polyps, colorectal cancer, IBD, HNPCC or FAPS. No h/o rectal bleeding, hematochezia, or unintentional wt loss w/in past 12 months. Patient has no contraindications for colonoscopy in general or to fleets prep.

## COLON FINDINGS:

(Supine) 4.8 x 0.0 mm round polyp identified in the descending colon at 84.8 cm from rectum.

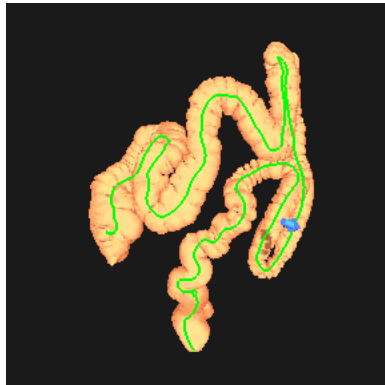

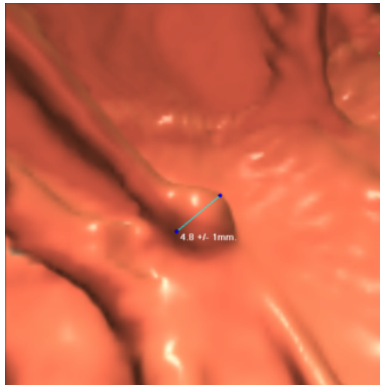

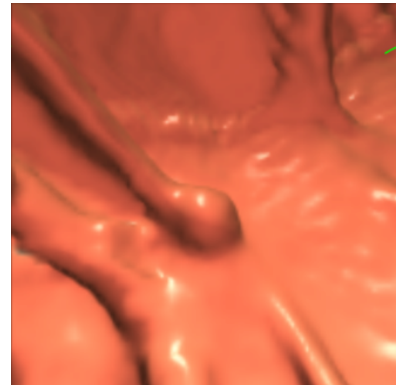

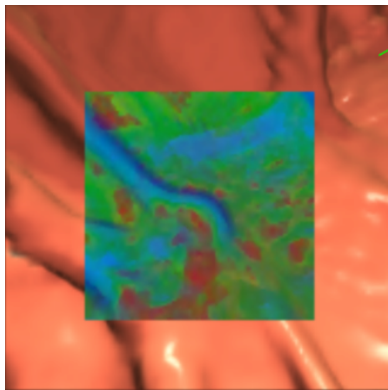

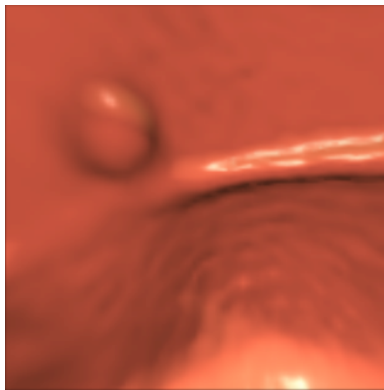

(Supine) 11.5 x 0.0 mm round polyp identified in the ascending colon at 190.4 cm from rectum.



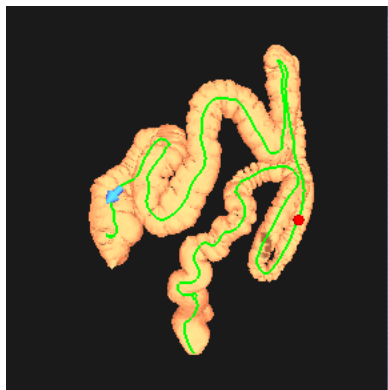

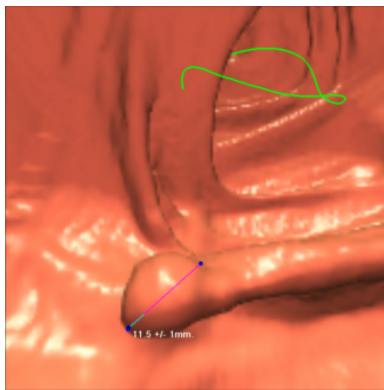

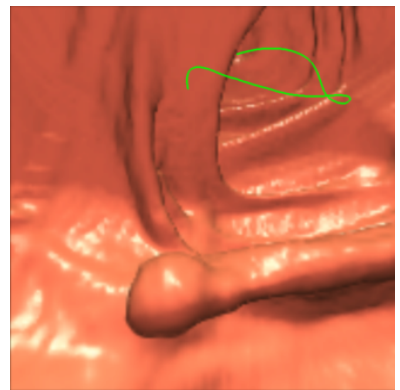

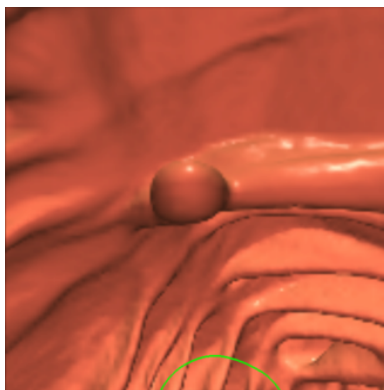

(Supine) Normal finding in the cecum at 198.5 cm from rectum.



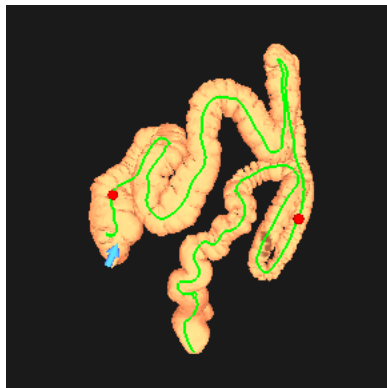

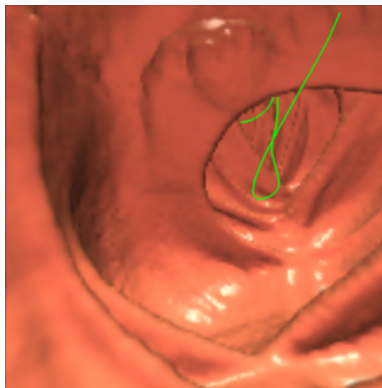

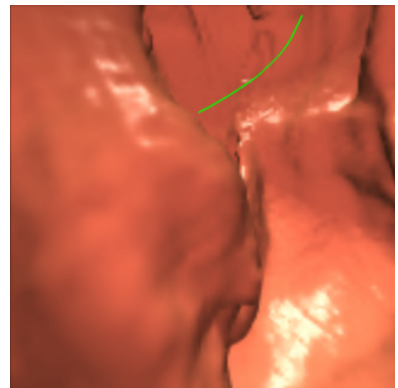

(Supine) 4.9 x 0.0 mm round polyp identified in the transverse colon at 157.3 cm from rectum.



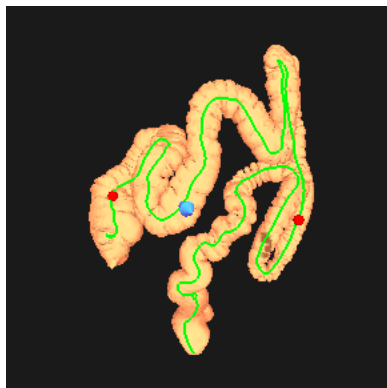

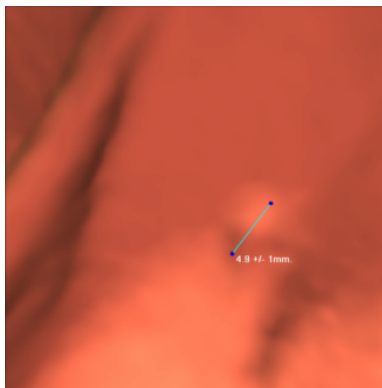

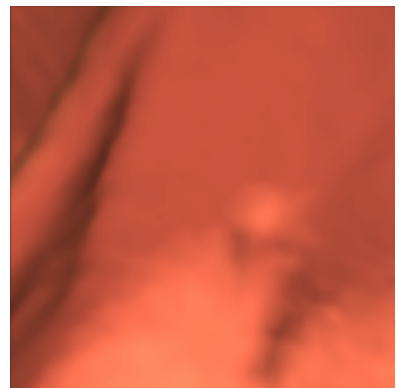

## IMPRESSION

---

- Multiple polyps in the ascending, transverse, and descending colon.

---

J. Richard Choi, ScD, MD