

#### PATIENT INFORMATION:

Patient: WRAMC VC-396M  
Patient ID:  
Study Date: 5/21/2003  
Referring Physician: HWANG INKU

#### INTRODUCTION:

A 59 year old female presents with:

##### Screening

Others: 59yo WF here for enrollment into Virtual Colonoscopy protocol. Patient states doing well w/o change in BM, wt loss, blood in stool. Patient ave risk for colon cancer w/o FH of colonic polyps, colon ca or polyposis syndromes. Patient w/o positive stool guiac test or h/o iron def anemia w/in past 6 months. Patient has had no prior evaluations for colon cancer screening including normal colonoscopies w/in 10 yrs, and normal ACBE w/in past 5 yrs. Patient w/o h/o adenomatous polyps, colorectal cancer, IBD, HNPCC or FAPS. No h/o rectal bleeding, hematochezia, or unintentional wt loss w/in past 12 months. Patient not pregnant or breast feeding and has no contraindications for colonoscopy in general or to fleets prep.

#### COLON FINDINGS:

(Prone) Normal finding in the cecum at 189.0 cm from rectum.



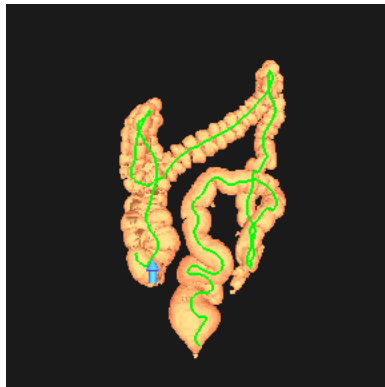

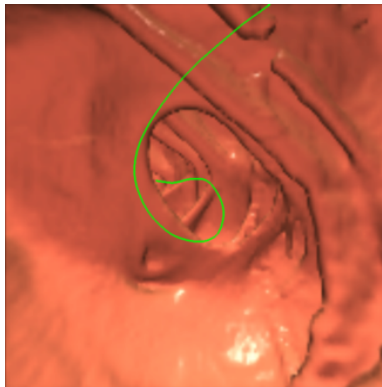

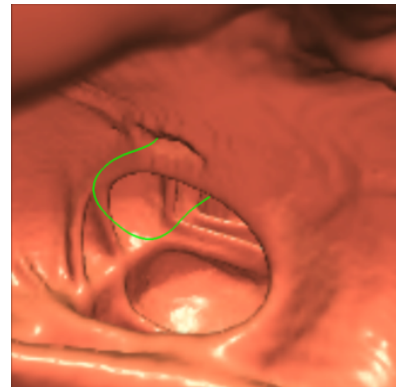

#### EXTRA-COLONIC FINDINGS:

Extra-Colonic Finding.  
Comments: - Left renal cyst



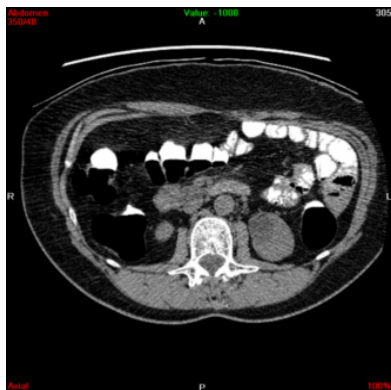

## IMPRESSION

---

- No significant colonic polyp is seen. Incidentally noted left sided renal cyst.

---

J. Richard Choi, ScD, MD