

**PATIENT INFORMATION:**

---

Patient: WRAMC VC-078M  
Patient ID:  
Study Date: 9/16/2002  
Referring Physician: HWANG INKU

**INTRODUCTION:**

---

A 50 year old male presents with:

Screening

Others: 49 yo AM here for enrollment into Virtual Colonoscopy protocol. Patient states doing well w/o change in BM, wt loss, blood in stool. Patient ave risk for colon cancer w/o FH of colonic polyps, colon ca or polyposis syndromes. Patient w/o positive stool guiac test or h/o iron def anemia w/in past 6 months. Patient has had no prior evaluations for colon cancer screening including normal colonoscopies w/in 10 yrs, and normal ACBE w/in past 5 yrs. Patient w/o h/o adenomatous polyps, colorectal cancer, IBD, HNPCC or FAPS. No h/o rectal bleeding, hematochezia, or unintentional wt loss w/in past 12 months. Patient not pregnant or breast feeding and has no contraindications for colonoscopy in general or to fleets prep. Patient presently at age 49 but will be 50 in Septeber 13, 2002. Would like to be enrolled in virtual colonoscopy.

**COLON FINDINGS:**

---

(Prone) Normal finding in the cecum at 157.9 cm from rectum.

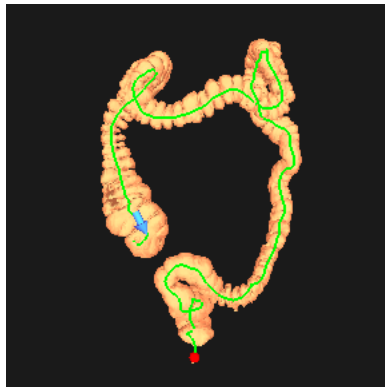

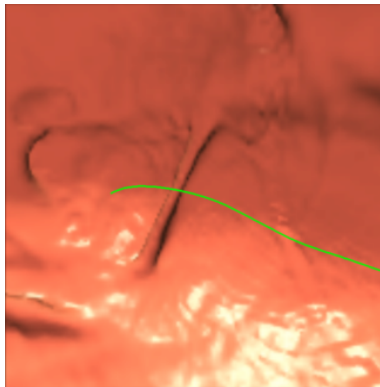

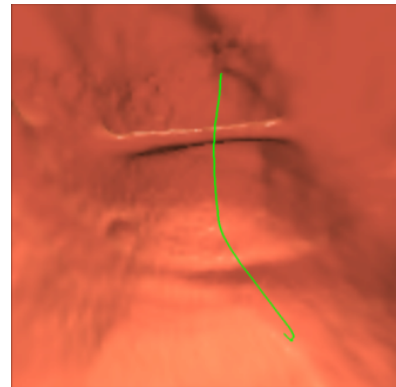

(Prone) Normal finding in the cecum at 161.1 cm from rectum.



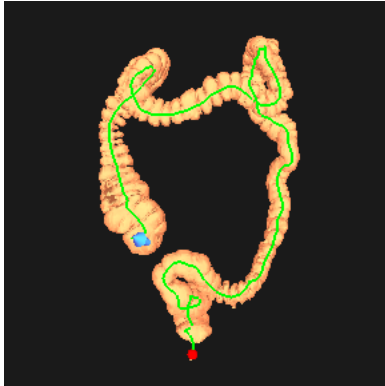

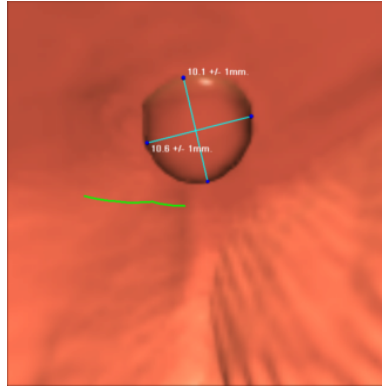

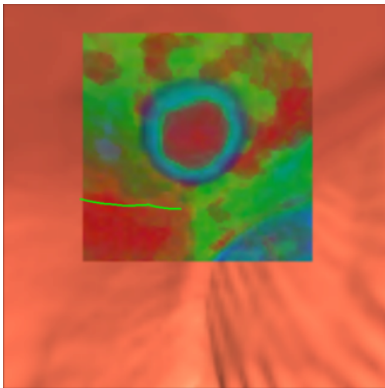

NON DISTENDED AREAS (distances measured from rectum):

Segment Sigmoid  
36.5 cm. - 51.7 cm.  
(Supine)



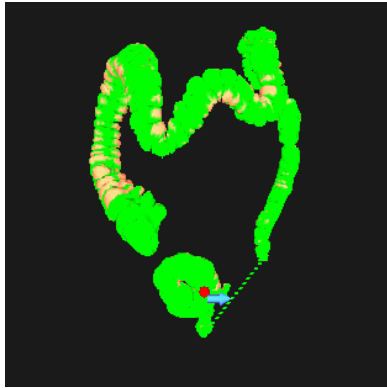

#### IMPRESSION

---

- No significant colonic polyps seen.

---

J. Richard Choi, ScD, MD