

PATIENT INFORMATION:

Patient: WRAMC VC-387M
Patient ID:
Study Date: 5/19/2003
Referring Physician: HWANG INKU

INTRODUCTION:

A 70 year old female presents with:

Screening

Others: 70 yo WF here for enrollment into Virtual Colonoscopy protocol. Patient states doing well w/o change in BM, wt loss, blood in stool. Patient ave risk for colon cancer w/o FH of colonic polyps, colon ca or polyposis syndromes. Patient w/o positive stool guiac test or h/o iron def anemia w/in past 6 months. Patient has had no prior evaluations for colon cancer screening including normal colonoscopies w/in 10 yrs, and normal ACBE w/in past 5 yrs. Patient w/o h/o adenomatous polyps, colorectal cancer, IBD, HNPCC or FAPS. No h/o rectal bleeding, hematochezia, or unintentional wt loss w/in past 12 months. Patient not pregnant or breast feeding and has no contraindications for colonoscopy in general or to fleets prep.

COLON FINDINGS:

(Prone) Normal finding in the cecum at 149.5 cm from rectum.

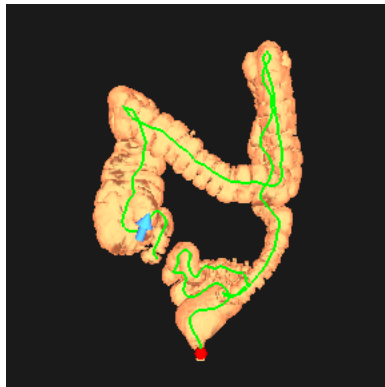

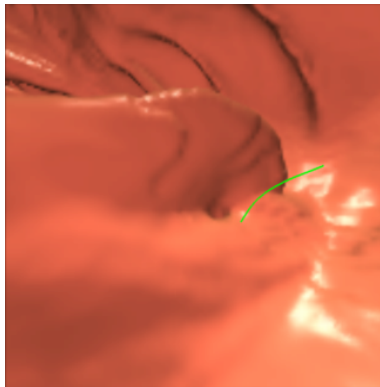

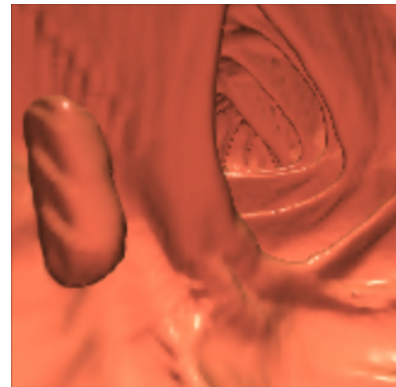

(Prone) Normal finding in the rectum at 6.5 cm from rectum.
Comments: - Enlarged right ovarian cyst.



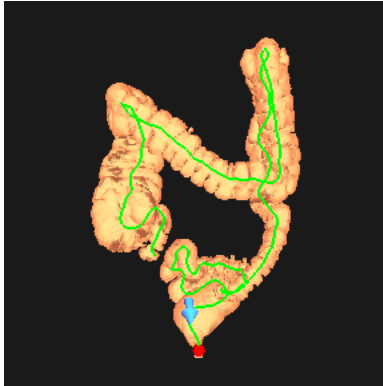

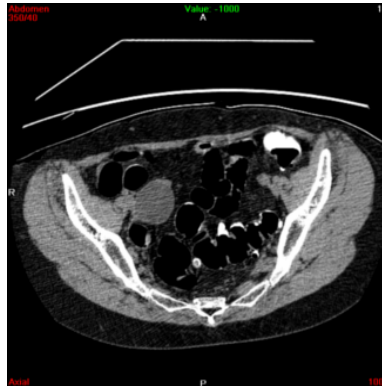

EXTRA-COLONIC FINDINGS:

Extra-Colonic Finding.
Comments: - Grade I anterolisthesis of L2 on L1



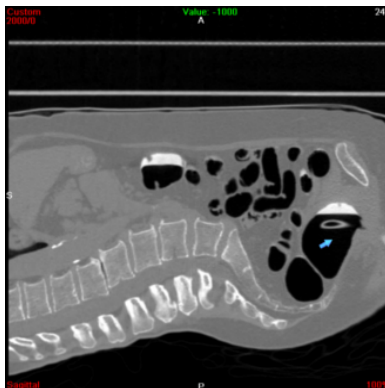

IMPRESSION

- No significant colonic polyp is seen. Incidentally noted anterolisthesis of L2 and enlarged right ovarian cyst. Pelvic US is recommended for further evaluation of the ovarian cyst in this post menopausal patient.

J. Richard Choi, ScD, MD