

## PATIENT INFORMATION:

Patient: WRAMC VC-386M  
Patient ID:  
Study Date: 5/16/2003  
Referring Physician: HWANG INKU

## INTRODUCTION:

A 50 year old male presents with:

### Screening

Others: 50 yo AM here for enrollment into Virtual Colonoscopy protocol. Patient states doing well w/o change in BM, wt loss, blood in stool. Patient ave risk for colon cancer w/o FH of colonic polyps, colon ca or polyposis syndromes. Patient w/o positive stool guaiac test or h/o iron def anemia w/in past 6 months. Patient has had no prior evaluations for colon cancer screening including normal colonoscopies w/in 10 yrs, and normal ACBE w/in past 5 yrs. Patient w/o h/o adenomatous polyps, colorectal cancer, IBD, HNPCC or FAPS. No h/o rectal bleeding, hematochezia, or unintentional wt loss w/in past 12 months. Patient not pregnant or breast feeding and has no contraindications for colonoscopy in general or to fleets prep.

## COLON FINDINGS:

(Supine) 5.1 x 0.0 mm round polyp identified in the sigmoid at 18.1 cm from rectum.

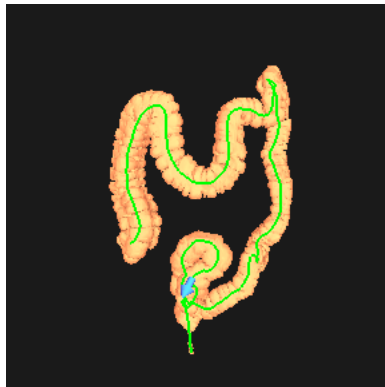

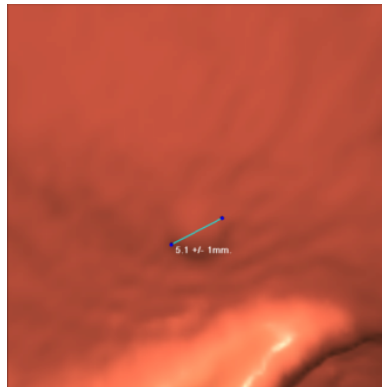

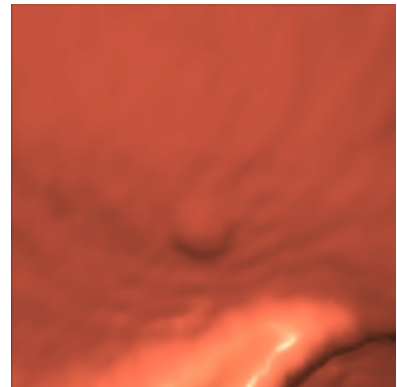

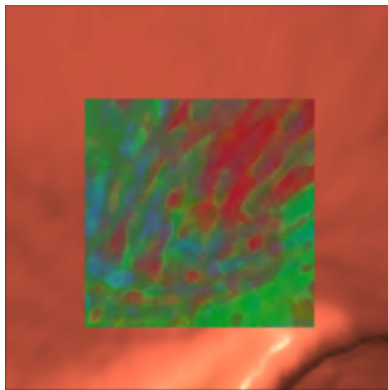

(Supine) Normal finding in the cecum at 155.9 cm from rectum.



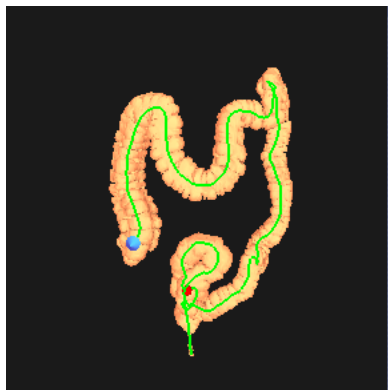

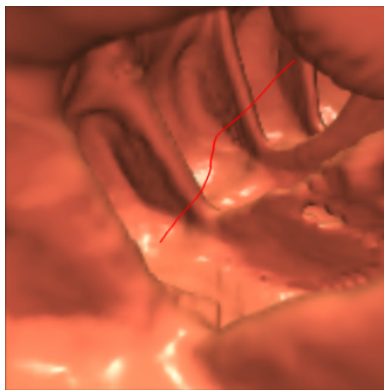

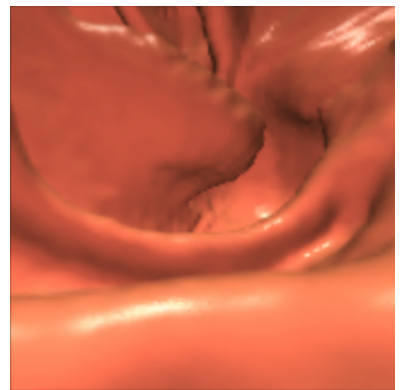

(Prone) 9.6 x 0.0 mm round polyp identified in the rectum at 10.4 cm from rectum.

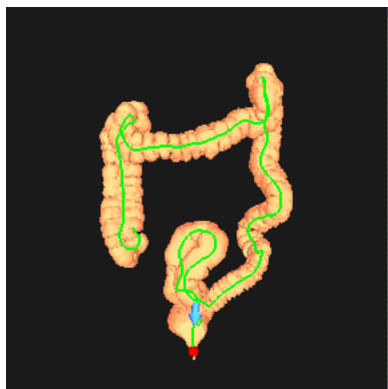

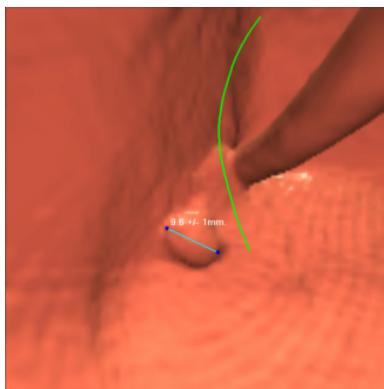

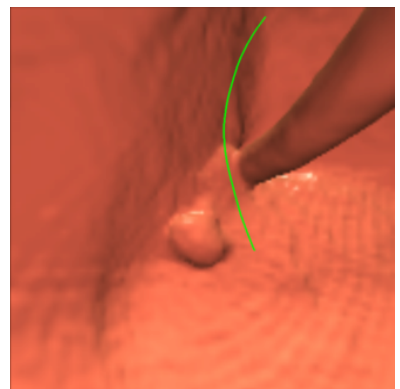

#### EXTRA-COLONIC FINDINGS:

---

Extra-Colonic Finding.  
Comments: - Bilateral renal stones.



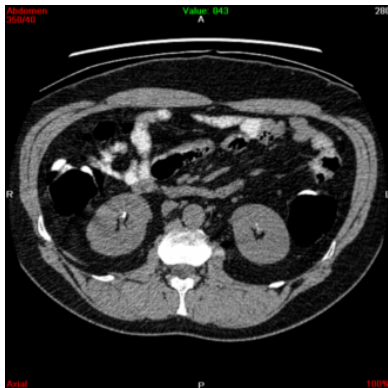

#### IMPRESSION

---

- Sessile polyps in the anus and sigmoid colon. Incidentally noted bilateral renal stones.

---

J. Richard Choi, ScD, MD