

PATIENT INFORMATION:

Patient: WRAMC VC-380M
Patient ID:
Study Date: 5/14/2003
Referring Physician: HWANG INKU

INTRODUCTION:

A 50 year old female presents for: elective 3D CT colonography.

Non-specific indications except: 50 yo AF here for enrollment into Virtual Colonoscopy protocol. Patient states doing well w/o change in BM, wt loss, blood in stool. Patient ave risk for colon cancer w/o FH of colonic polyps, colon ca or polyposis syndromes. Patient w/o positive stool guaiac test or h/o iron def anemia w/in past 6 months. Patient has had no prior evaluations for colon cancer screening including normal colonoscopies w/in 10 yrs, and normal ACBE w/in past 5 yrs. Patient w/o h/o adenomatous polyps, colorectal cancer, IBD, HNPCC or FAPS. No h/o rectal bleeding, hematochezia, or unintentional wt loss w/in past 12 months. Patient not pregnant or breast feeding and has no contraindications for colonoscopy in general or to fleets prep.

COLON FINDINGS:

(Supine) Normal finding in the cecum at 161.7 cm from rectum.



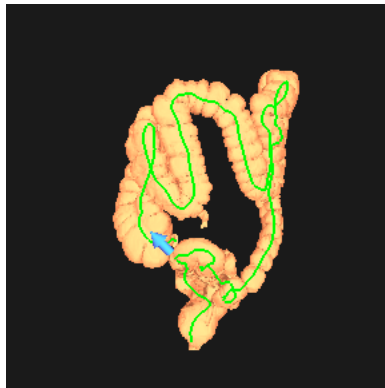

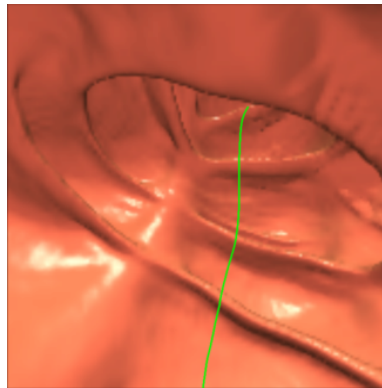

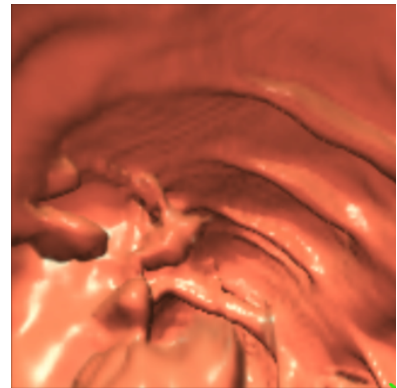

IMPRESSION

- No significant colonic polyp is seen.

J. Richard Choi, ScD, MD