

**PATIENT INFORMATION:**

---

Patient: WRAMC VC-073M  
Patient ID:  
Study Date: 9/12/2002  
Referring Physician: HWANG INKU

**INTRODUCTION:**

---

A 52 year old male presents with:

Screening

Others: 69 yo AAM here for enrollment into Virtual Colonoscopy protocol. Patient states doing well w/o change in BM, wt loss, blood in stool. Patient ave risk for colon cancer w/o FH of colonic polyps, colon ca or polyposis syndromes. Patient w/o positive stool guiac test or h/o iron def anemia w/in past 6 months. Patient has had no prior evaluations for colon cancer screening including normal colonoscopies w/in 10 yrs, and normal ACBE w/in past 5 yrs. Patient w/o h/o adenomatous polyps, colorectal cancer, IBD, HNPCC or FAPS. No h/o rectal bleeding, hematochezia, or unintentional wt loss w/in past 12 months. Patient not pregnant or breast feeding and has no contraindications for colonoscopy in general or to fleets prep.

**COLON FINDINGS:**

---

(Prone) Normal finding in the cecum at 186.8 cm from rectum.

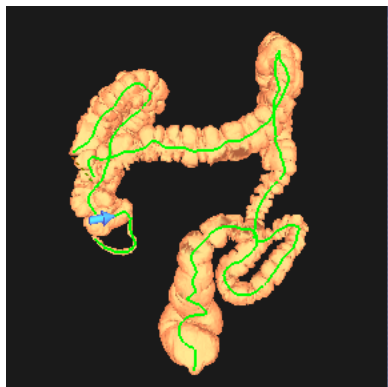

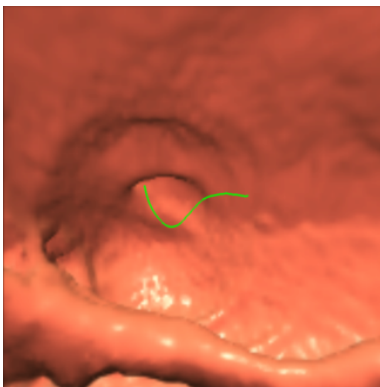

NON DISTENDED AREAS (distances measured from rectum):

Segment Sigmoid  
52.8 cm. - 55.4 cm.  
(Supine)



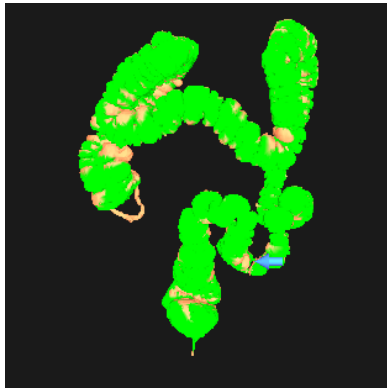

Segment Sigmoid  
58.9 cm. - 62.8 cm.  
(Supine)



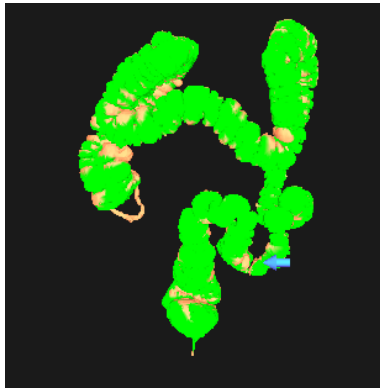

Segment Ascending colon  
143.8 cm. - 149.1 cm.  
(Prone)



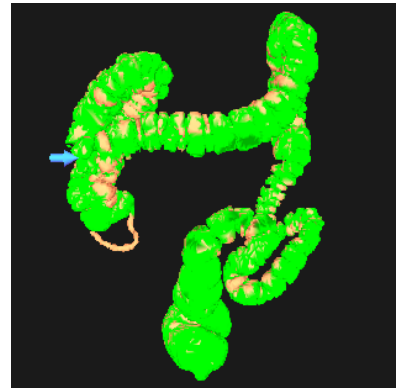

IMPRESSION

- No significant colonic polyps seen.

J. Richard Choi, ScD, MD