

PATIENT INFORMATION:

Patient: WRAMC VC-062M
Patient ID:
Study Date: 8/22/2002
Referring Physician: HWANG INKU

INTRODUCTION:

A 57 year old male presents with:

Screening

Others: 57 y/o AA male here for enrollment into Virtual Colonoscopy protocol. Patient states doing well w/o change in BM, wt loss, blood in stool. Patient ave risk for colon cancer w/o FH of colonic polyps, colon ca or polyposis syndromes. Patient w/o positive stool guiac test or h/o iron def anemia w/in past 6 months. Patient has had no prior evaluations for colon cancer screening including normal colonoscopies w/in 10 yrs, and normal ACBE w/in past 5 yrs. Patient w/o h/o adenomatous polyps, colorectal cancer, IBD, HNPCC or FAPS. No h/o rectal bleeding, hematochezia, or unintentional wt loss w/in past 12 months. Patient not pregnant or breast feeding and has no contraindications for colonoscopy in general or to fleets prep.

COLON FINDINGS:

(Supine) Normal finding in the ascending colon at 148.0 cm from rectum.



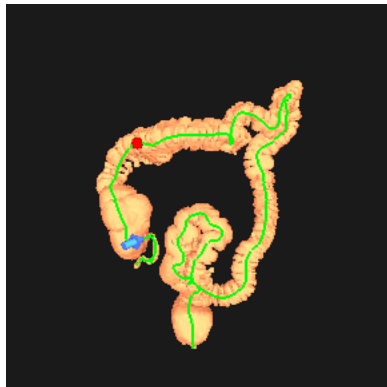

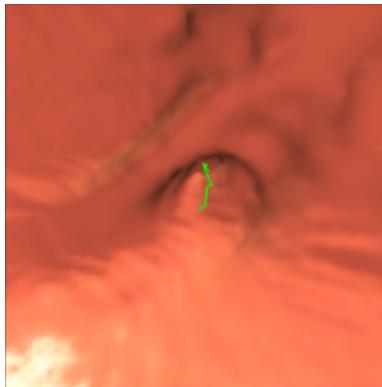

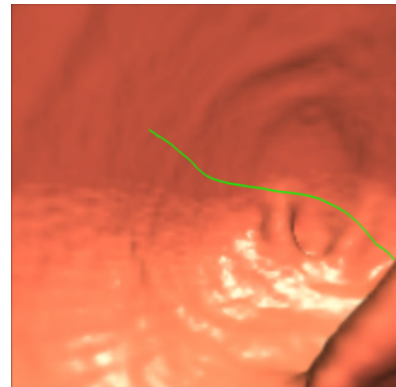

(Prone) 5.0 x 5.0 mm round polyp identified in the transverse colon at 134.3 cm from rectum with similar to colon wall translucency feature.



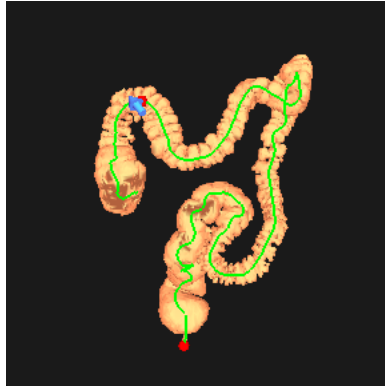

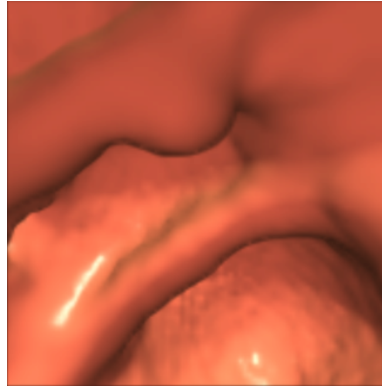

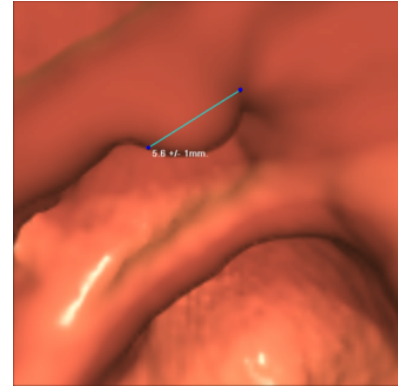

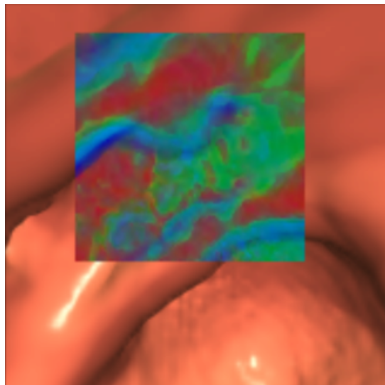

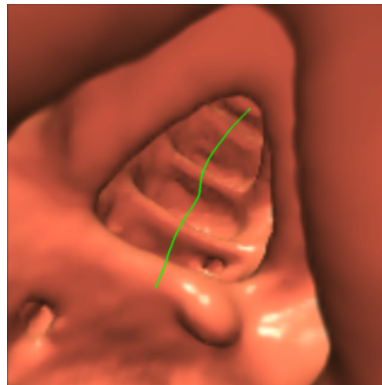

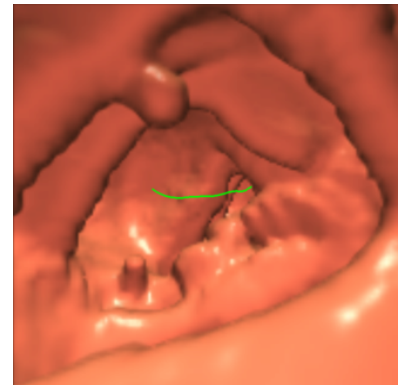

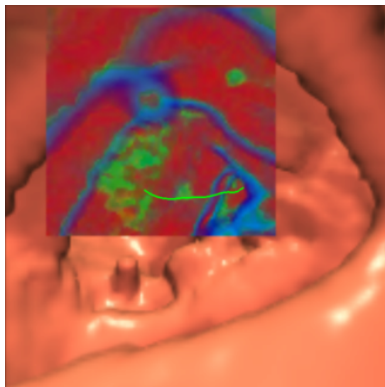

IMPRESSION

- 5mm sessile polyp in proximal transverse colon.

J. Richard Choi, ScD, MD