

PATIENT INFORMATION:

Patient: WRAMC VC-357M
Patient ID:
Study Date: 4/30/2003
Referring Physician: NAPIERKOWSKI JOHN J

INTRODUCTION:

A 58 year old male presents with:

Screening

Others: 58 yo WM here for enrollment into Virtual Colonoscopy protocol. Patient states doing well w/o change in BM, wt loss, blood in stool. Patient ave risk for colon cancer w/o FH of colonic polyps, colon ca or polyposis syndromes. Patient w/o positive stool guiac test or h/o iron def anemia w/in past 6 months. Patient has had no prior evaluations for colon cancer screening including normal colonoscopies w/in 10 yrs, and normal ACBE w/in past 5 yrs. Patient w/o h/o adenomatous polyps, colorectal cancer, IBD, HNPCC or FAPS. No h/o rectal bleeding, hematochezia, or unintentional wt loss w/in past 12 months. Patient has no contraindications for colonoscopy in general or to fleets prep.

COLON FINDINGS:

(Supine) 7.9 x 0.0 mm round polyp identified in the transverse colon at 97.7 cm from rectum.



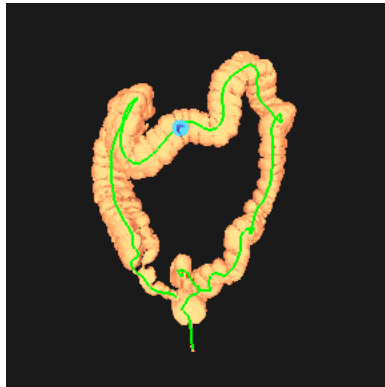

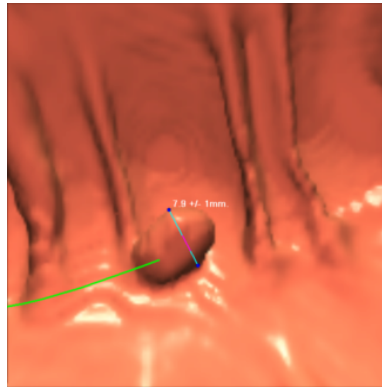

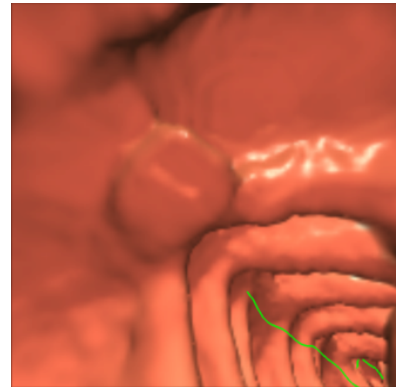

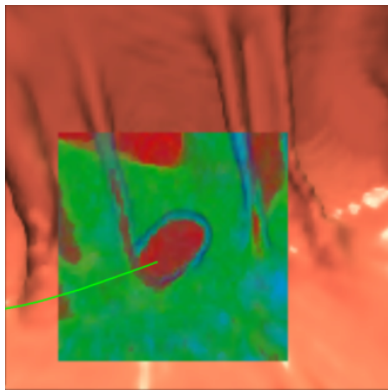

(Prone) Normal finding in the cecum at 151.2 cm from rectum.



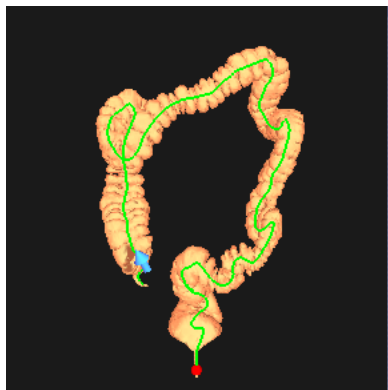

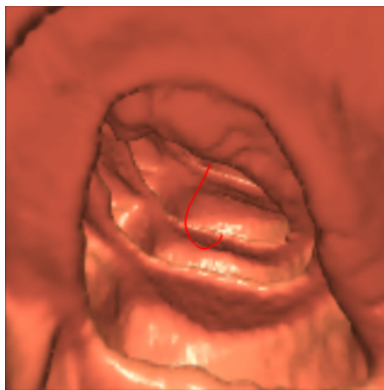

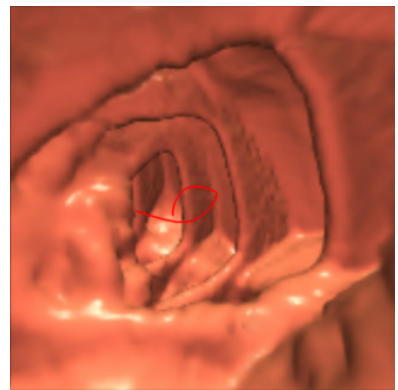

EXTRA-COLONIC FINDINGS:

Extra-Colonic Finding.
Comments: - Gallstones



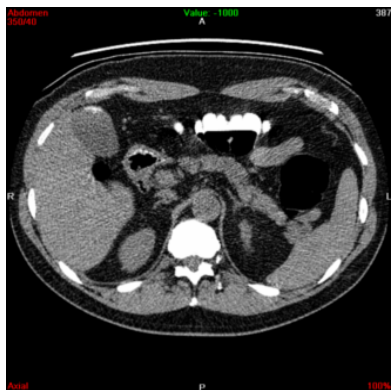

OTHER FINDINGS:

- Gallstones

IMPRESSION

- 8mm pedunculated polyp in the transverse colon. Gallstones are incidentally noted.

J. Richard Choi, ScD, MD