

PATIENT INFORMATION:

Patient: WRAMC VC-050M
Patient ID:
Study Date: 8/12/2002
Referring Physician: HWANG INKU

INTRODUCTION:

A 50 year old female presents with:

Screening

Others: 50 yo WF referred by PCM for colon ca screening interested in Virtual Colonoscopy protocol. Patient states doing well w/o change in BM, wt loss, blood in stool. Patient ave risk for colon cancer w/o FH of colonic polyps, colon ca or polyposis syndromes. Patient w/o positive stool guiac test or h/o iron def anemia w/in past 6 months. Patient has had no prior evaluations for colon cancer screening including normal colonoscopies w/in 10 yrs, and normal ACBE w/in past 5 yrs. Patient w/o h/o adenomatous polyps, colorectal cancer, IBD, HNPCC or FAPS. No h/o rectal bleeding, hematochezia, or unintentional wt loss w/in past 12 months. Patient not pregnant or breast feeding and has no contraindications for colonoscopy in general or to fleets prep.

COLON FINDINGS:

(Prone) Normal finding in the cecum at 190.3 cm from rectum.

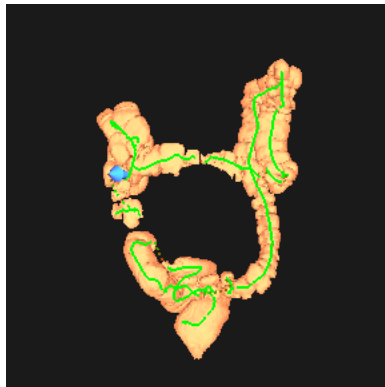

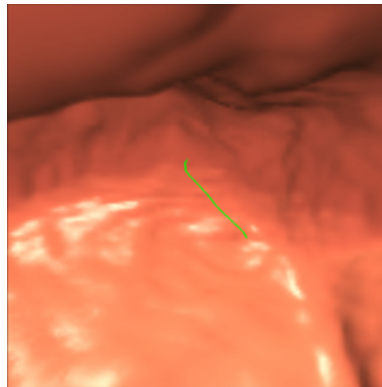

NON DISTENDED AREAS (distances measured from rectum):

Segment Sigmoid
28.6 cm. - 30.5 cm.
(Supine)



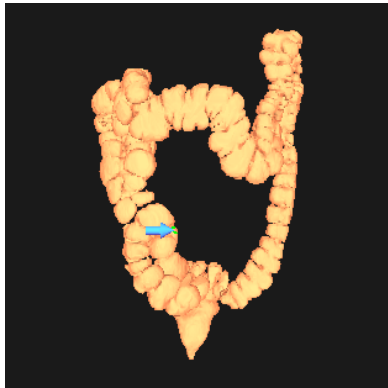

Segment Sigmoid
51.7 cm. - 54.2 cm.
(Supine)



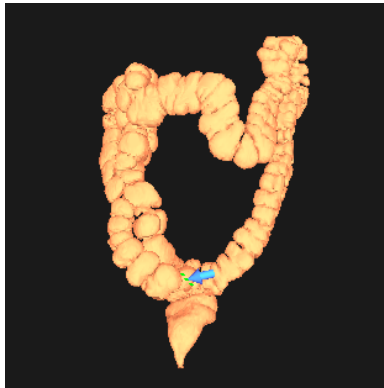

Segment Descending colon
56.7 cm. - 59.4 cm.
(Supine)



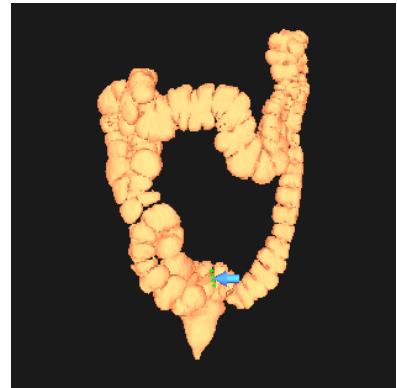

Segment Descending colon
61.7 cm. - 62.6 cm.
(Supine)



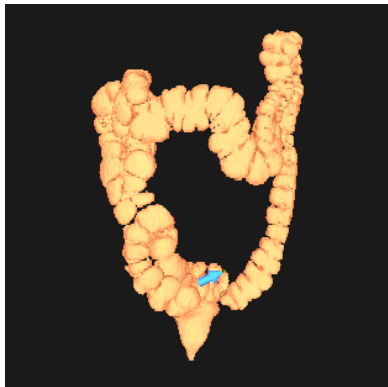

Segment Descending colon
64.7 cm. - 68.1 cm.
(Supine)



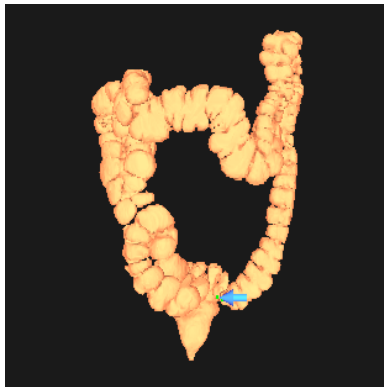

Segment Descending colon
70.5 cm. - 71.5 cm.
(Supine)



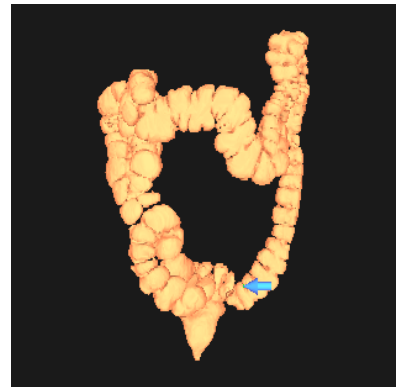

Segment Descending colon
92.7 cm. - 93.2 cm.
(Supine)



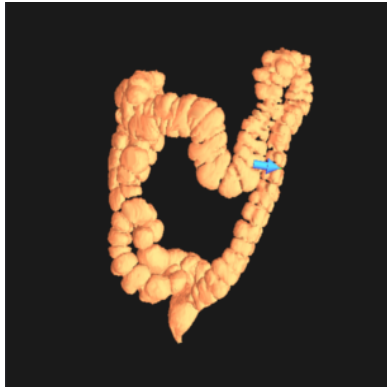

Segment Ascending colon
145.3 cm. - 155.1 cm.
(Supine)



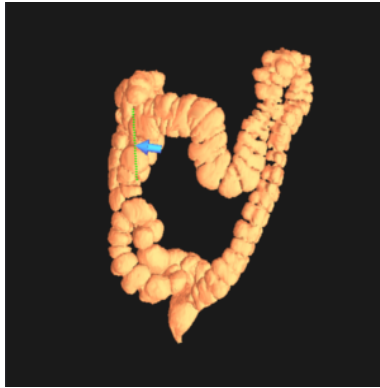

Segment Ascending colon
175.0 cm. - 184.4 cm.
(Supine)



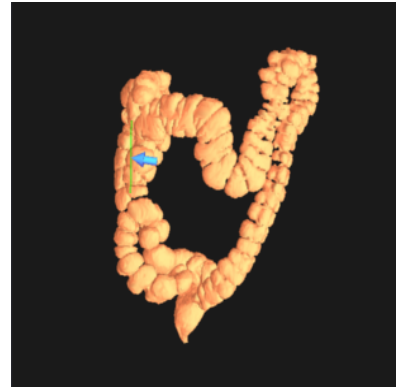

OTHER FINDINGS:

- Uterine fibroids

IMPRESSION

- No significant colonic polyps seen. Uterine fibroids.

J. Richard Choi, ScD, MD